

Notions élémentaires d'imagerie du coude

2019

Incidence de face



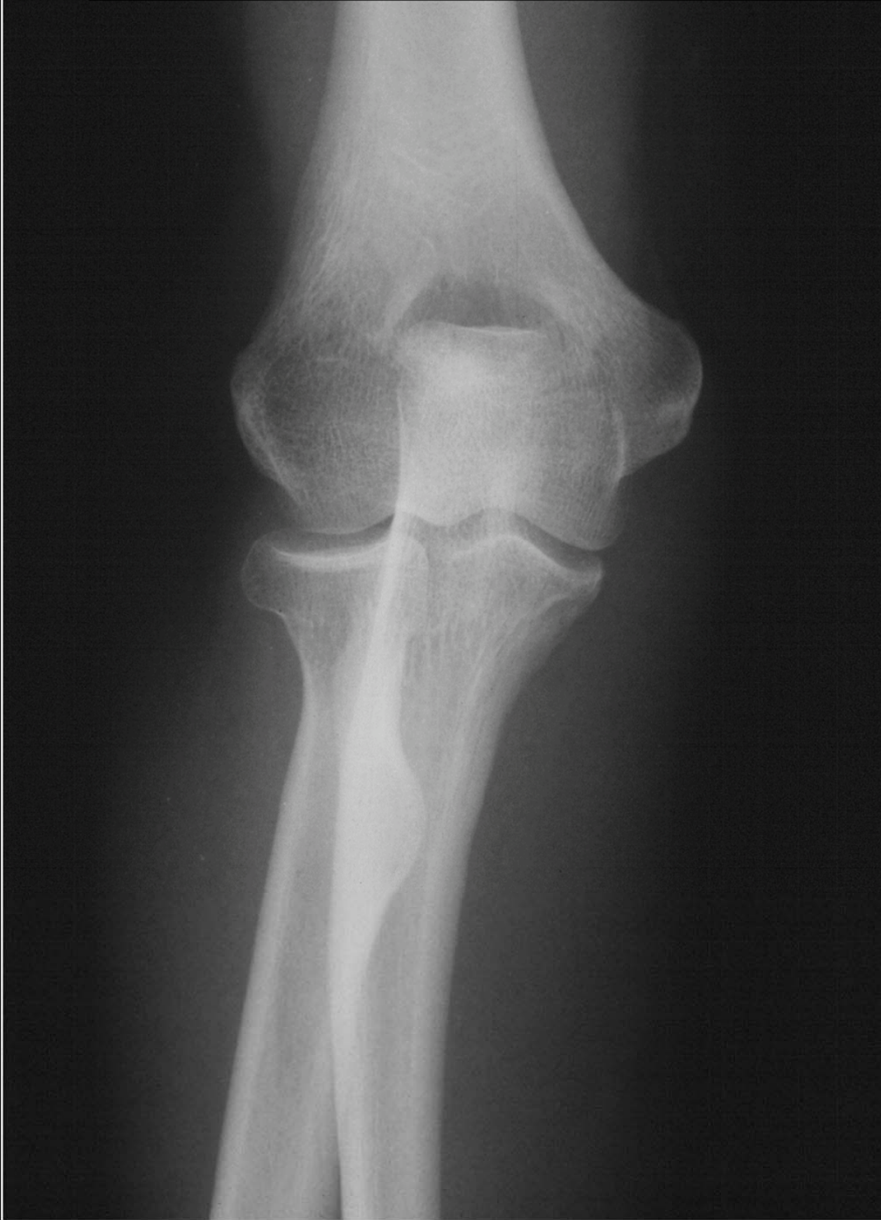

de profil



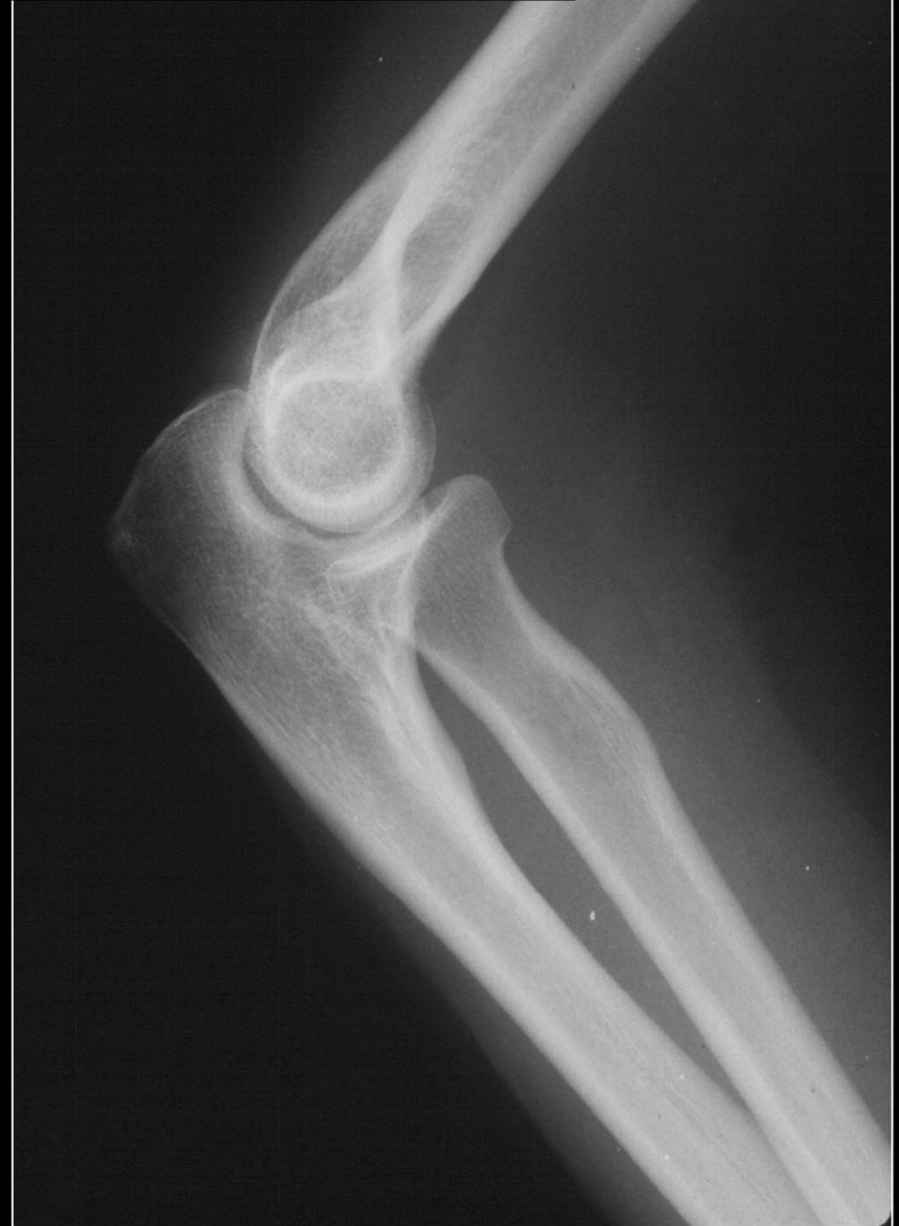

FACE

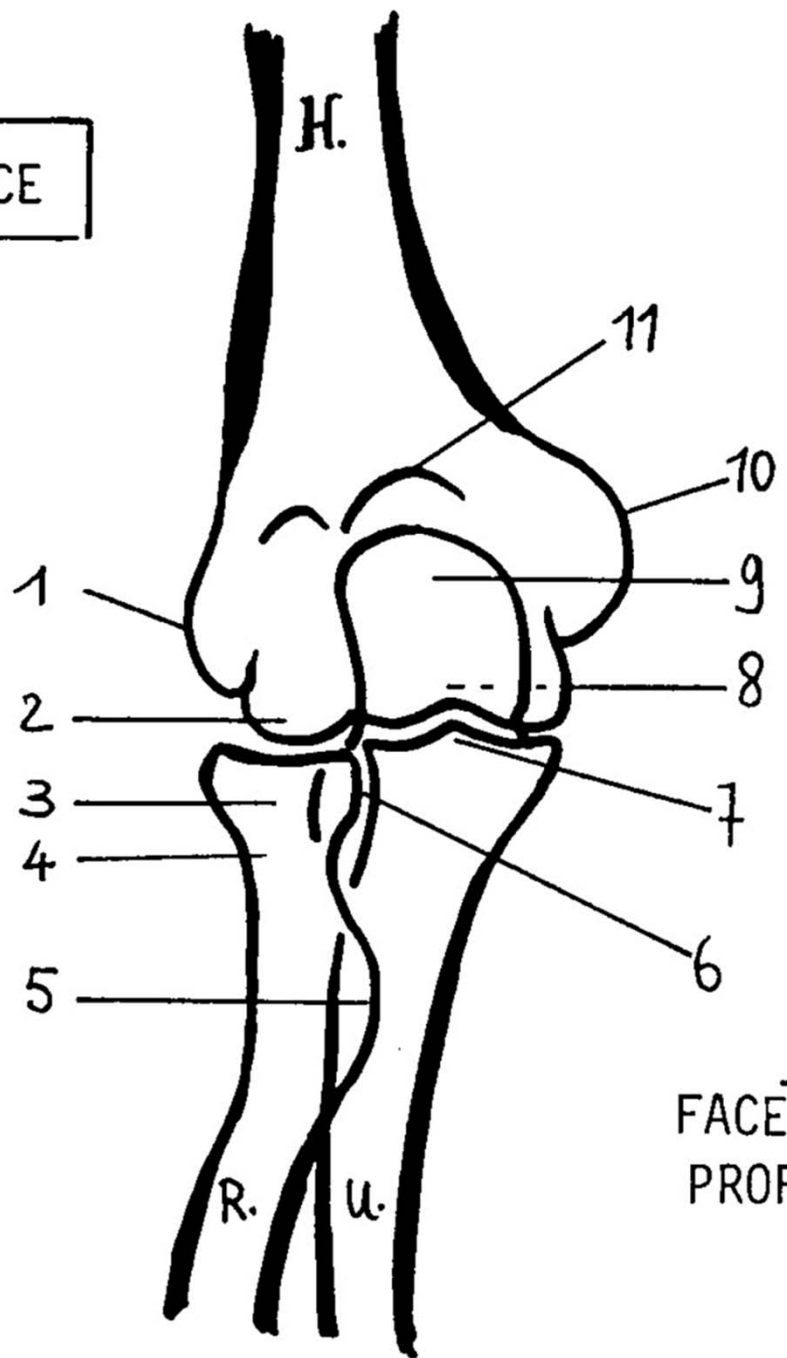

PROFIL

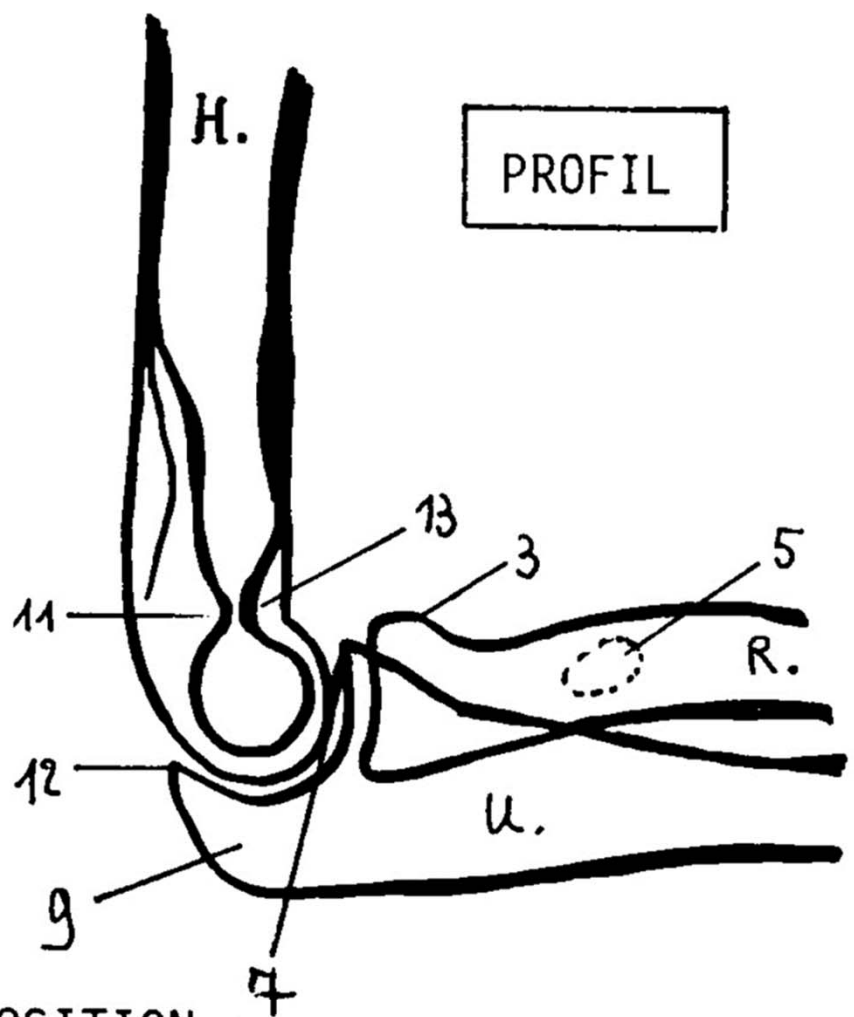

POSITION :

FACE : Extension/supination
 PROFIL : Flexion 90°, semipronation



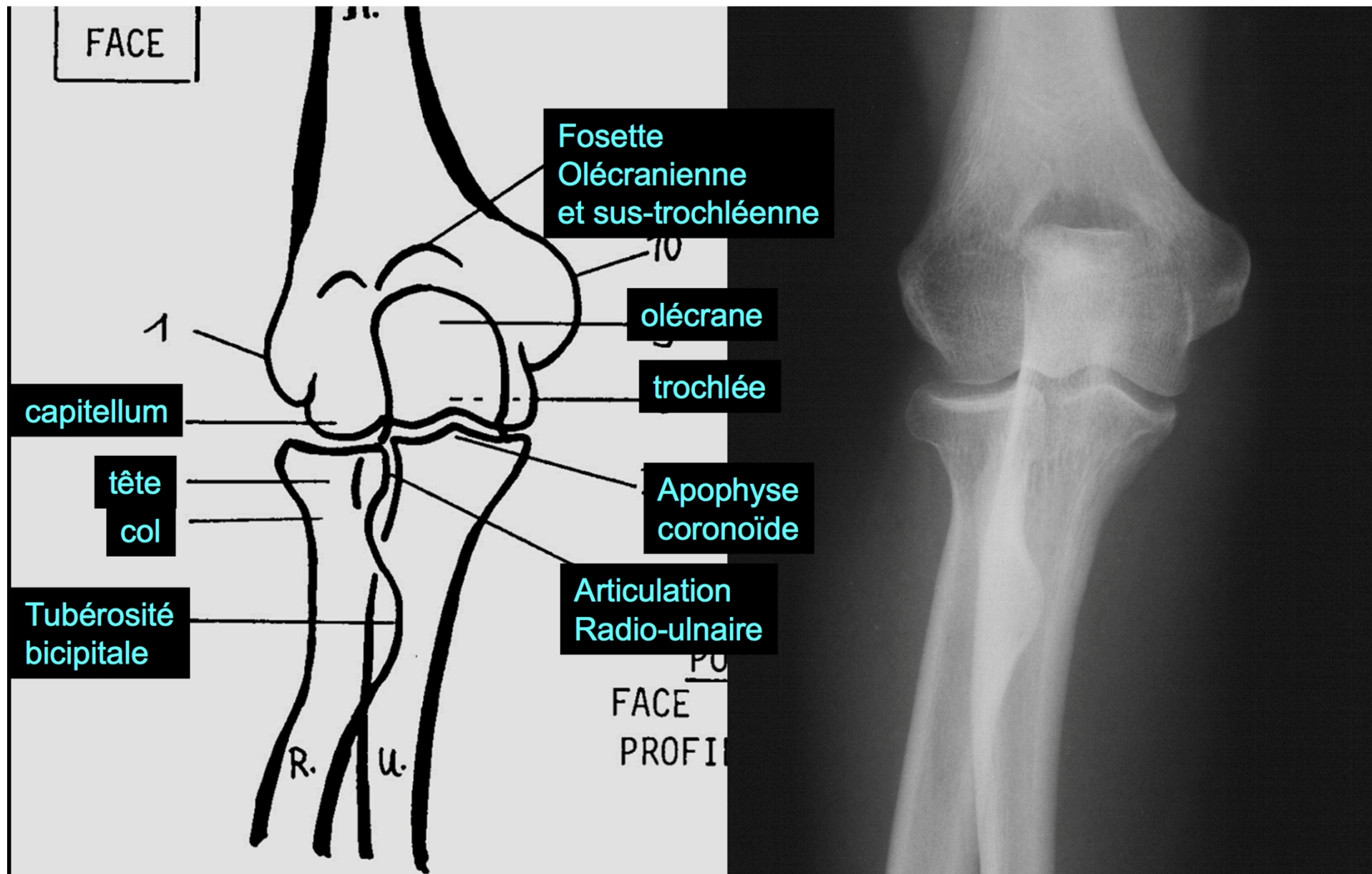

& Épicondyles , médial et latéral

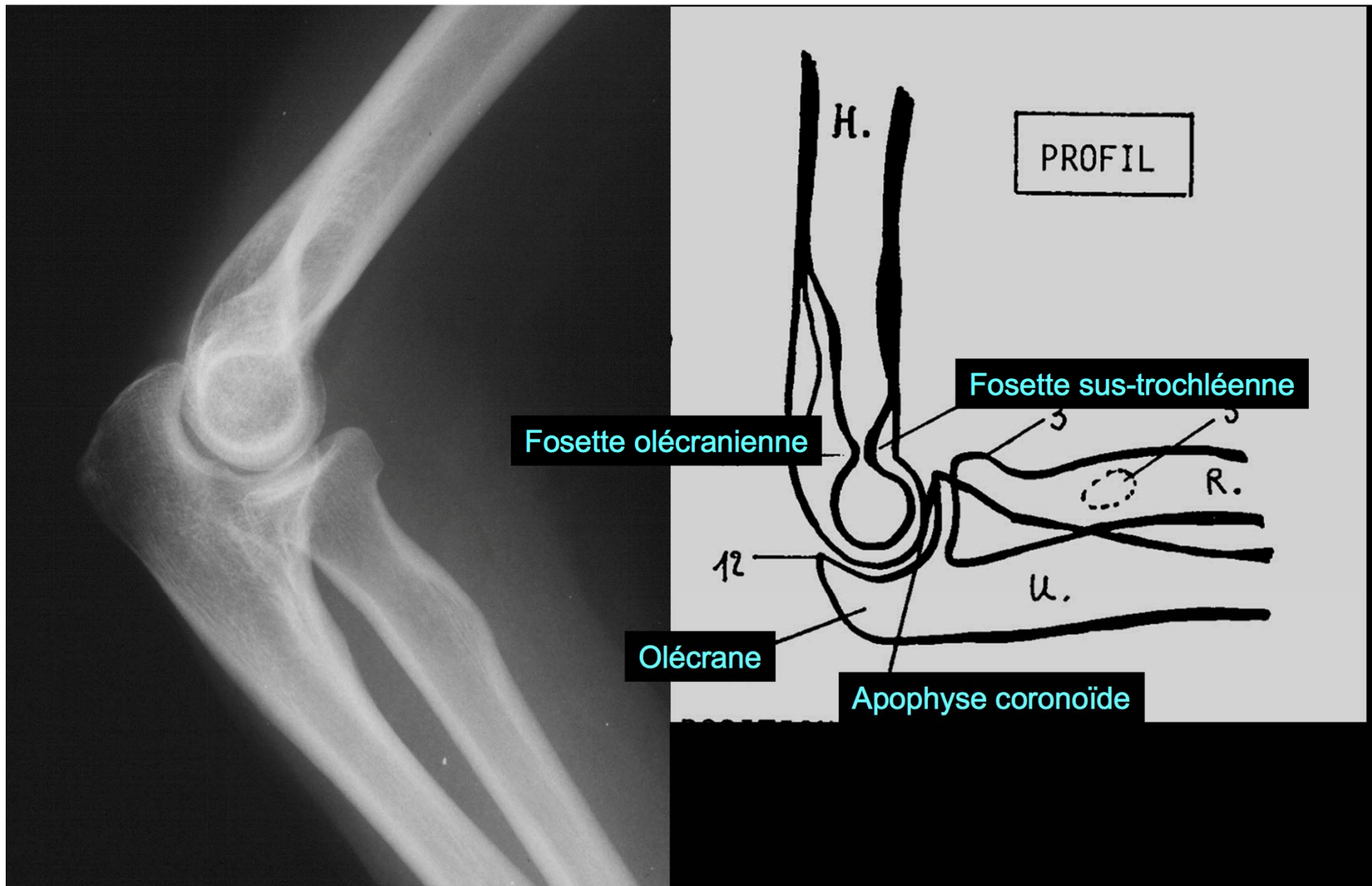

Replis graisseux

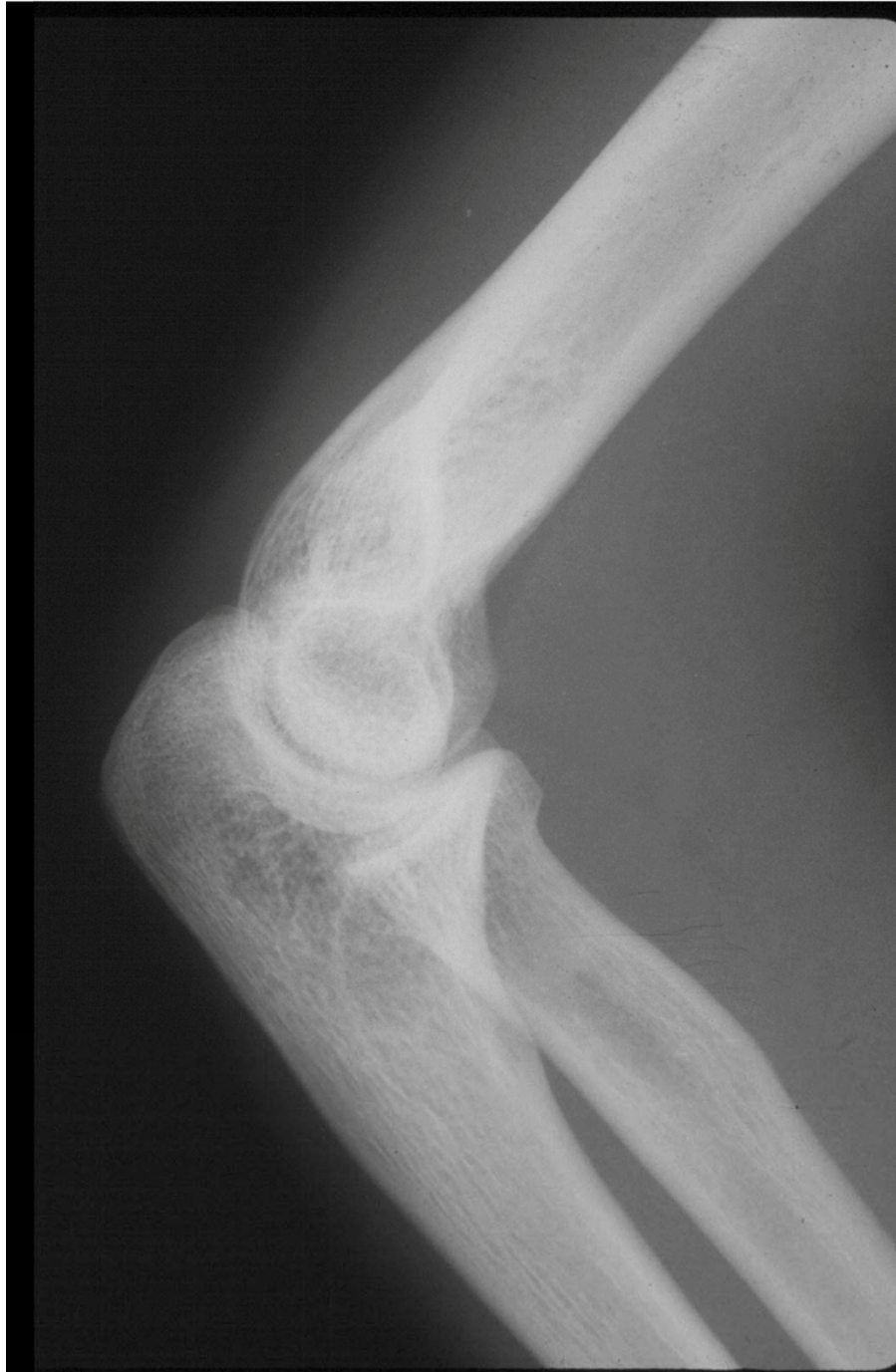

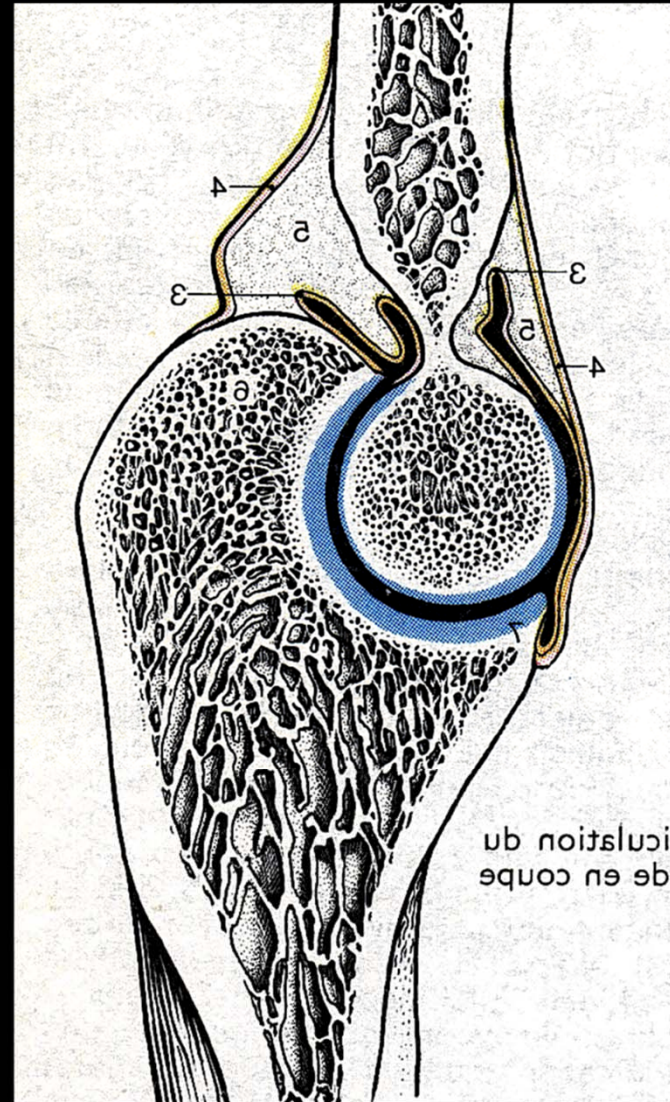

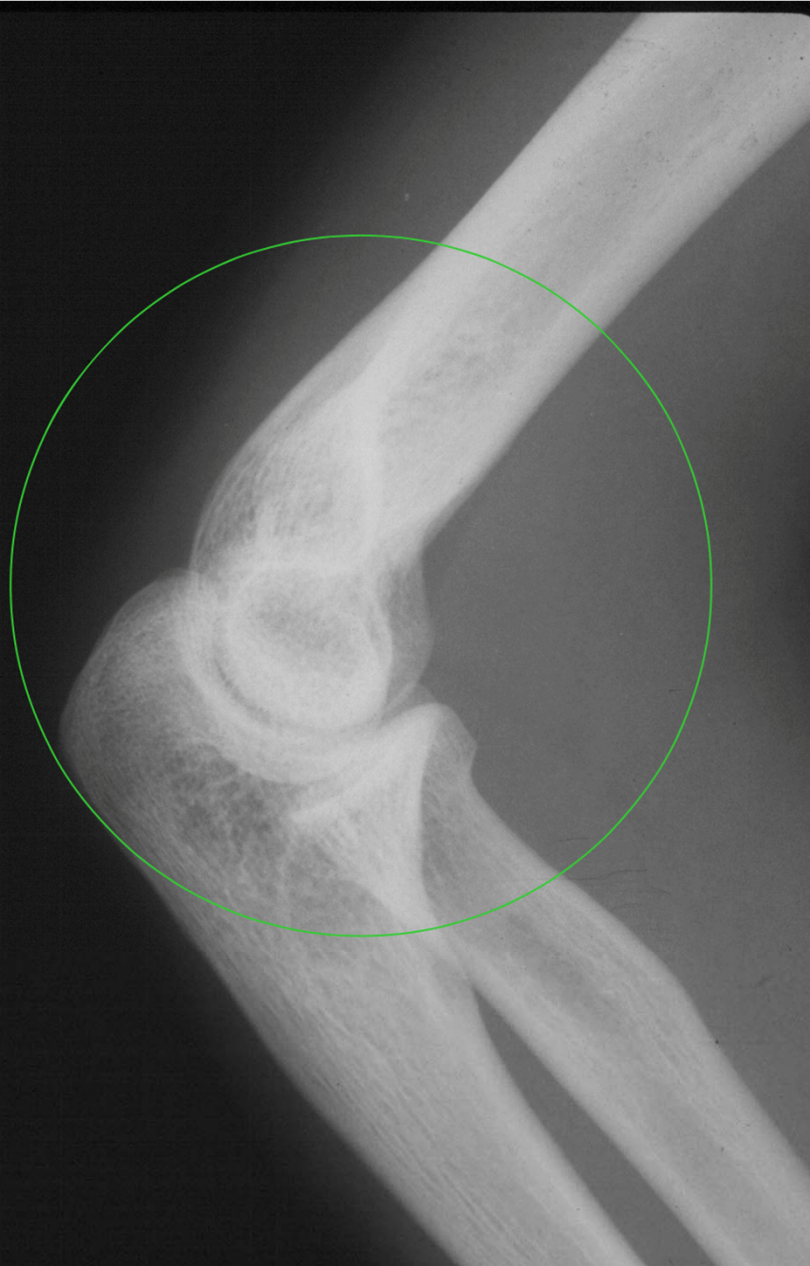

Replis graisseux



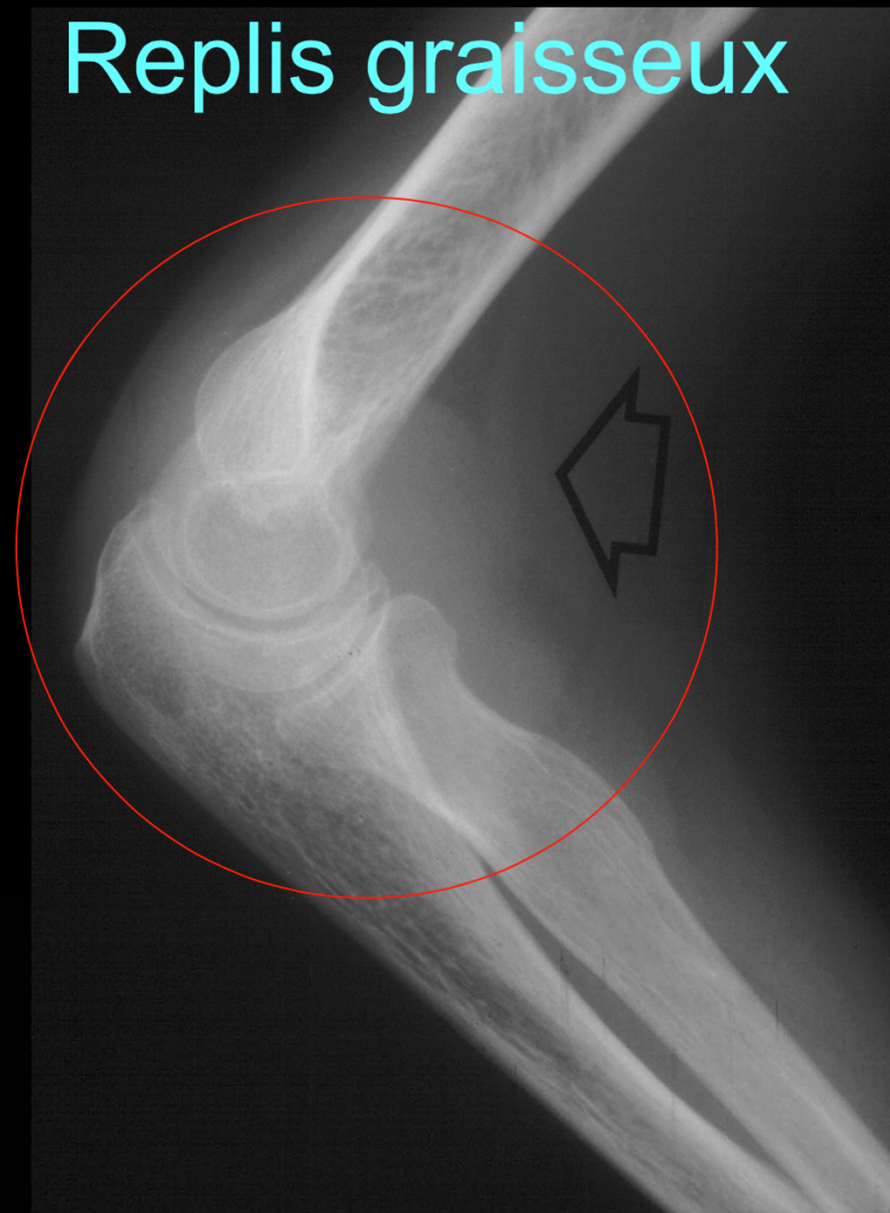

Replis graisseux



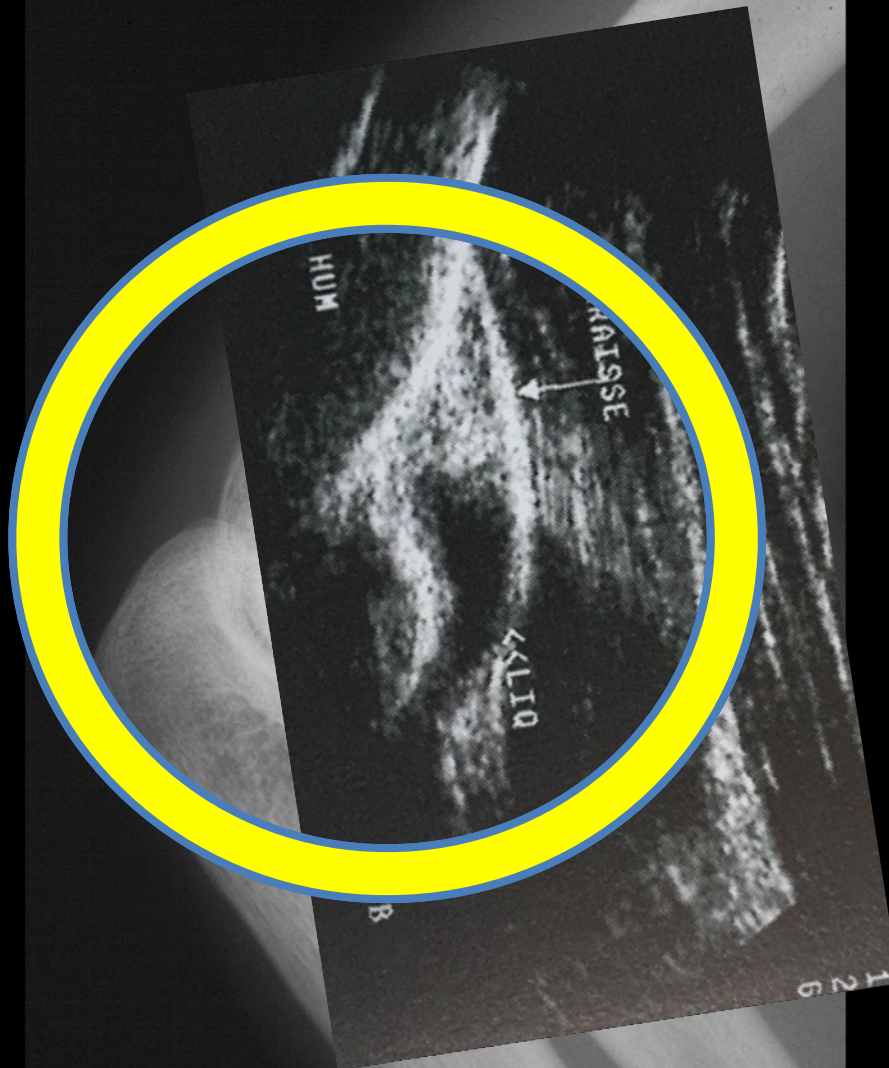

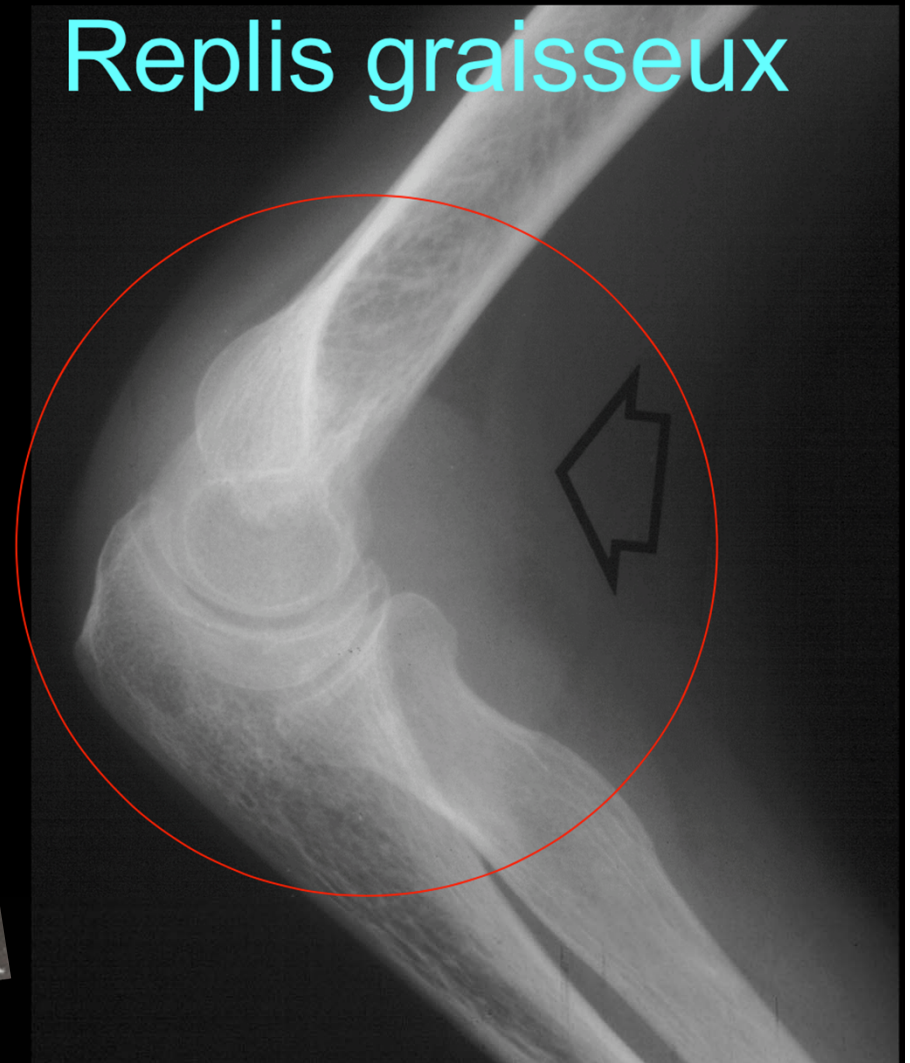

Illustrations échographiques : Dr JL Brasseur et M Tardieu,
Échographie du système locomoteur, Masson, 1999

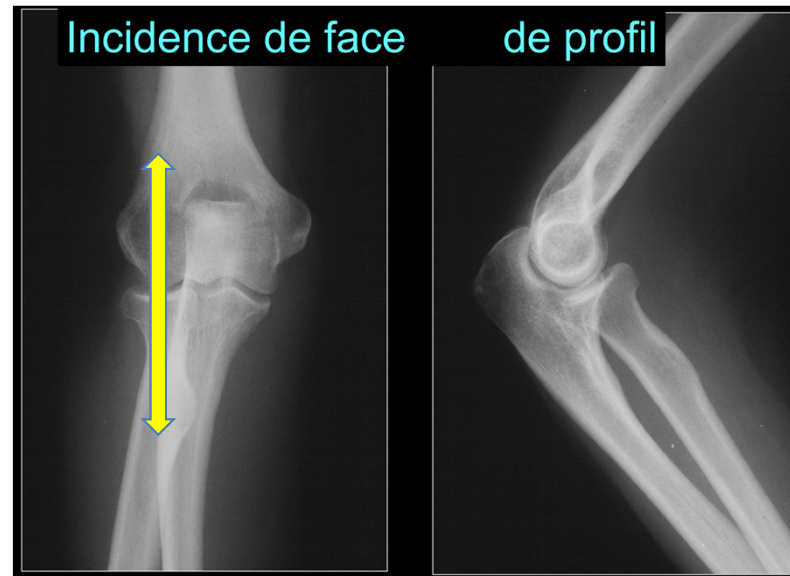

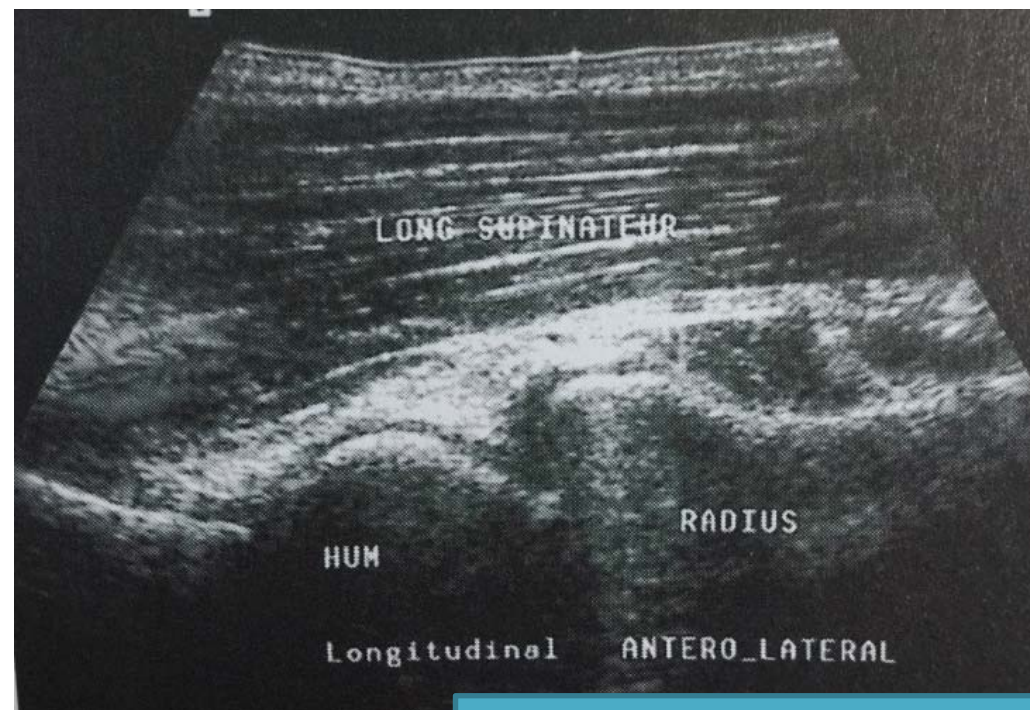

Illustrations échographiques : Dr JL Brasseur et M Tardieu,
Echographie du système locomoteur, Masson, 1999

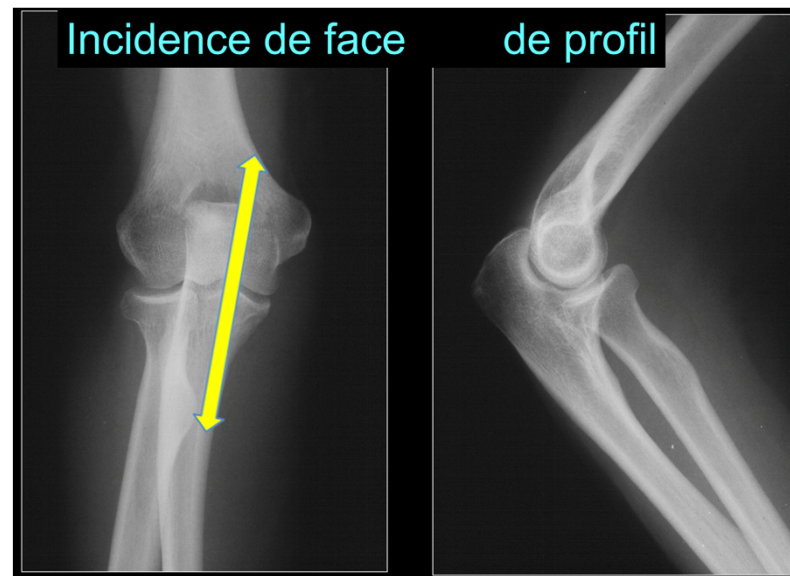

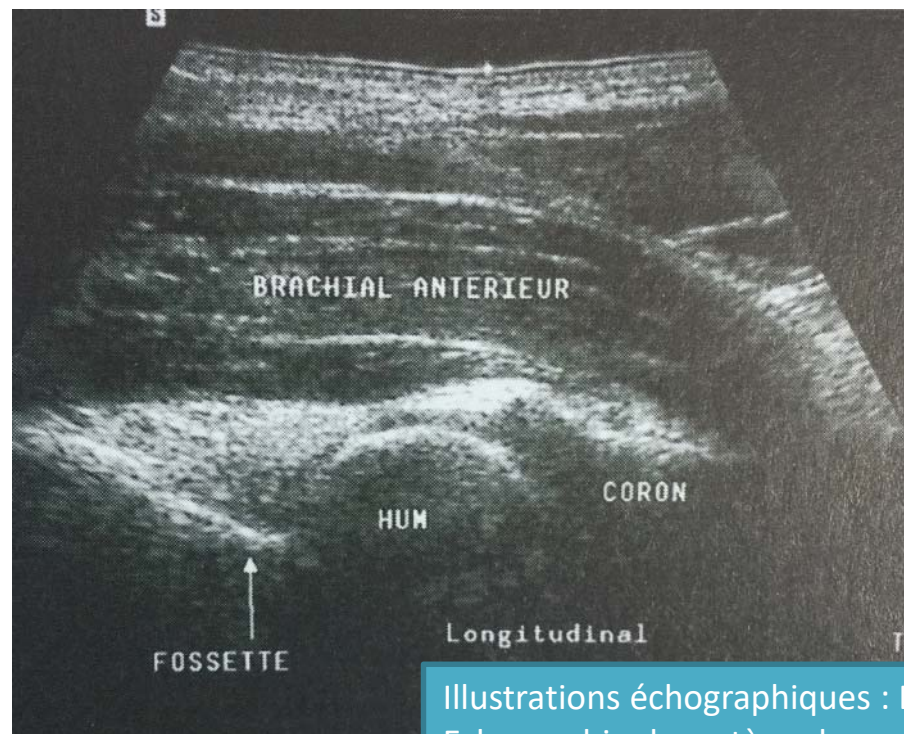

Illustrations échographiques : Dr JL Brasseur et M Tardieu,
Echographie du système locomoteur, Masson, 1999

Coude Enfant



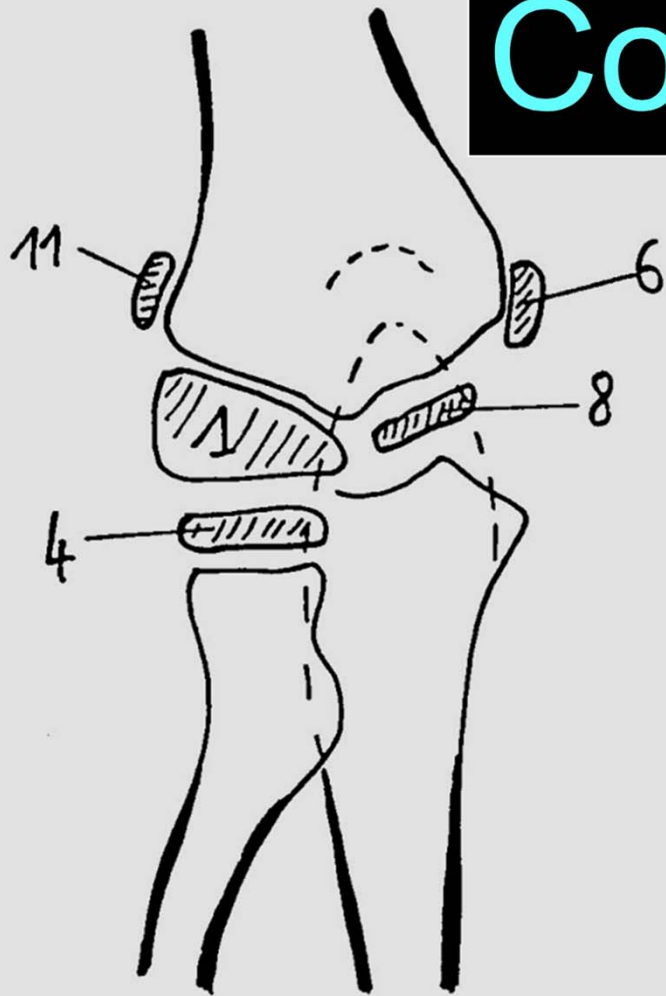

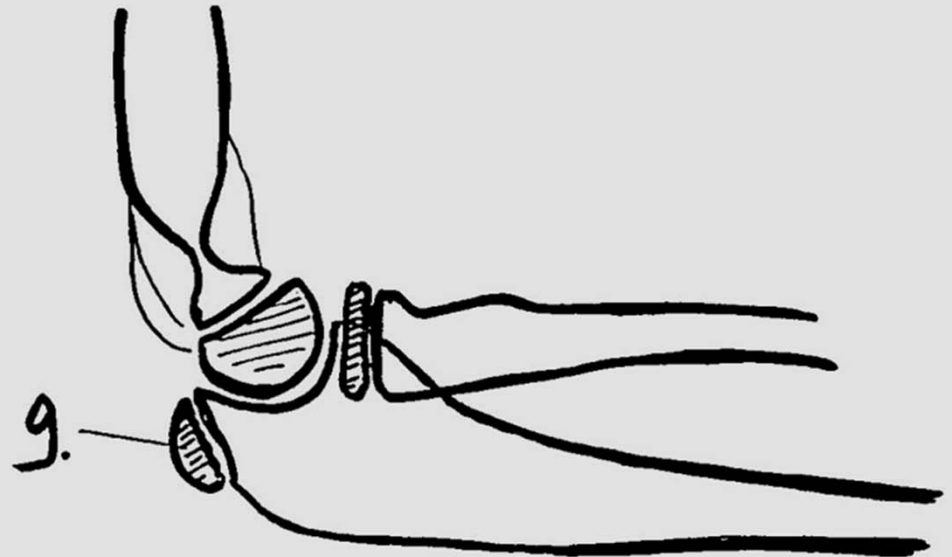

- 1 capitellum
- 4 tête radiale
- 6 Épicondyle médial
- 8 trochlée
- 9 olécrâne
- 11 épicondyle latéral



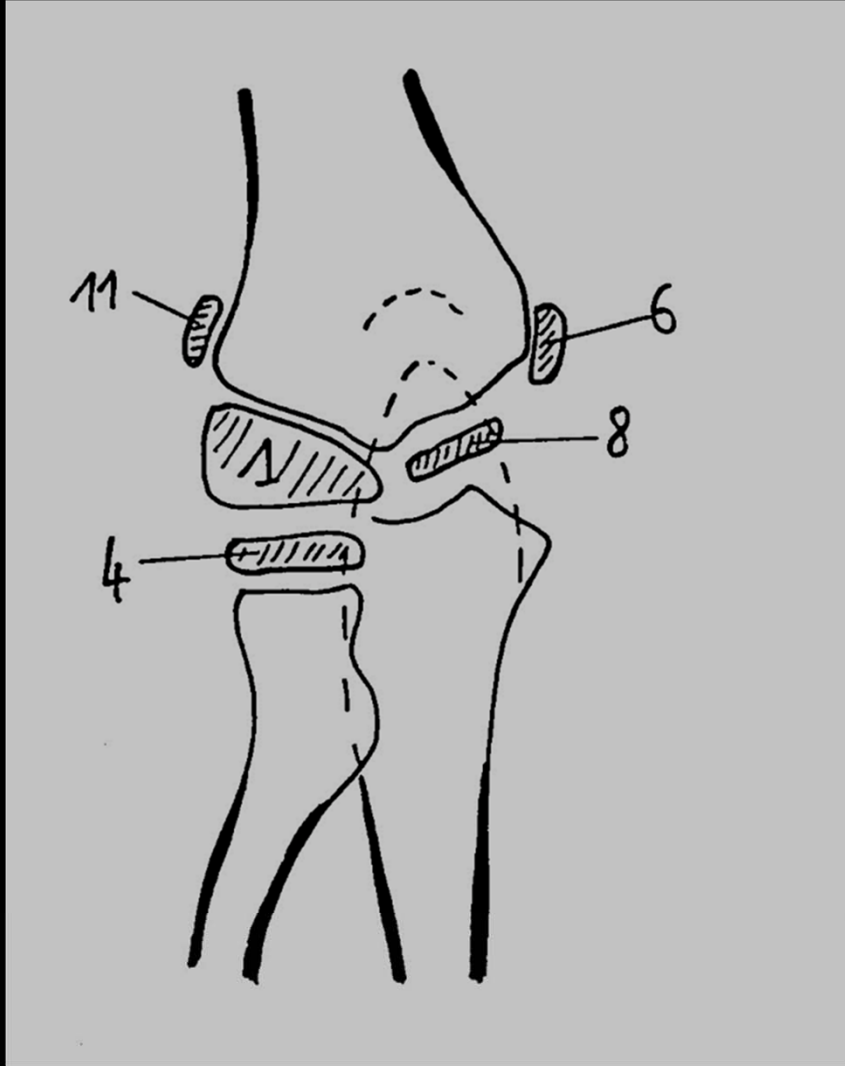

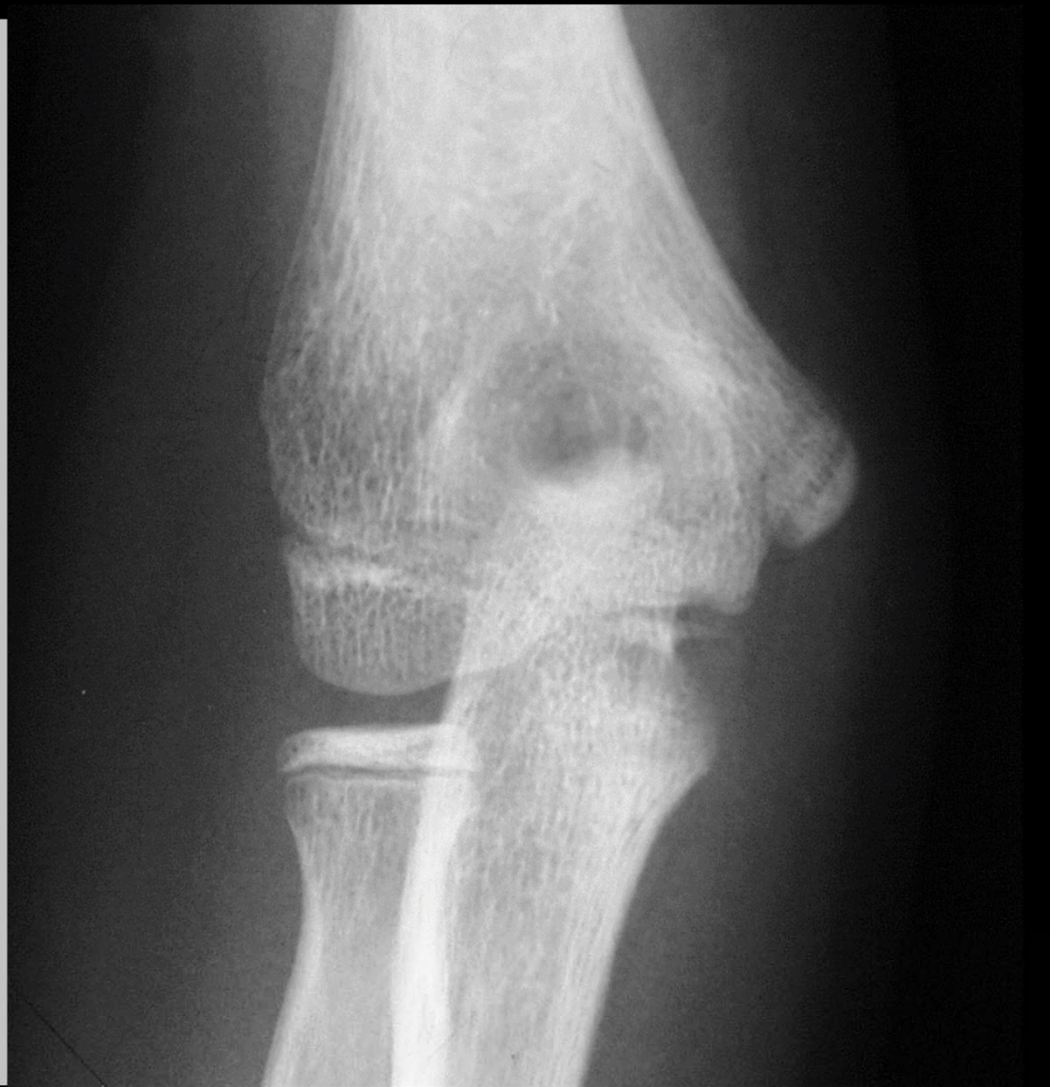

> 8 ans, < 11 ans



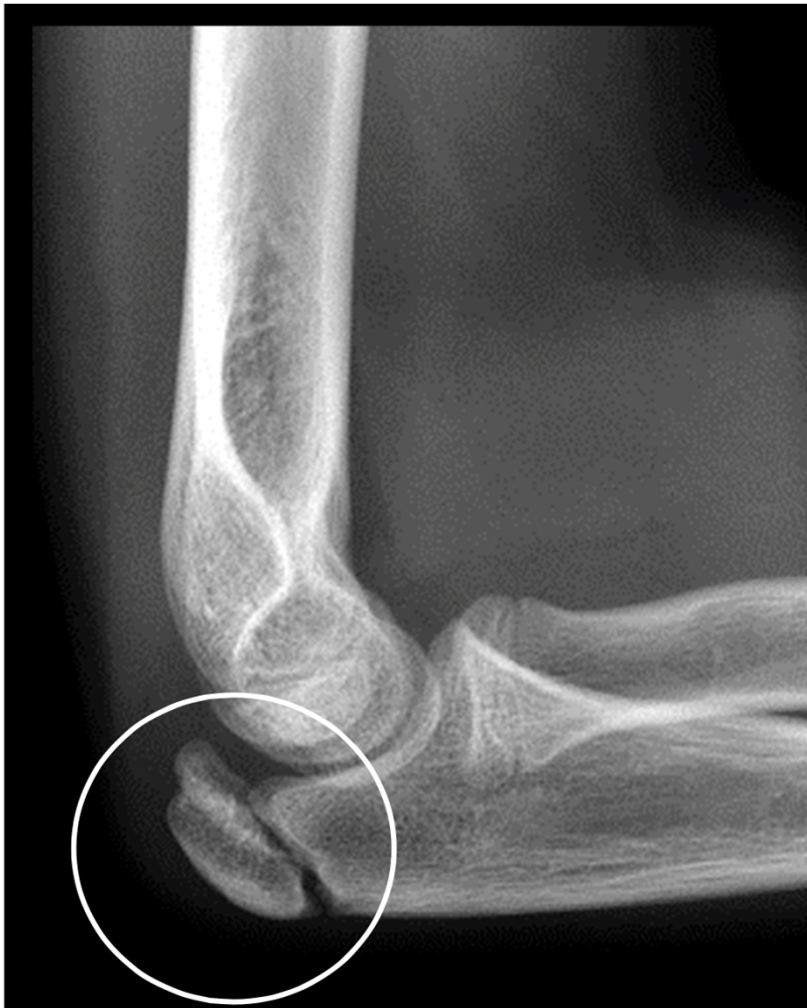

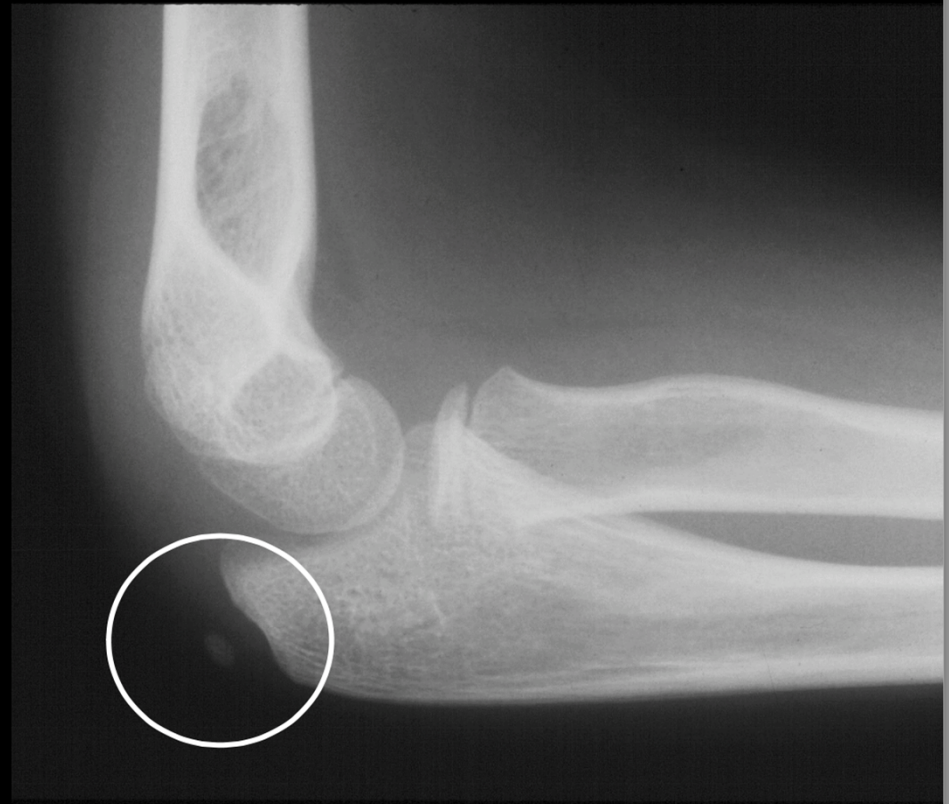

≥ 9 ANS









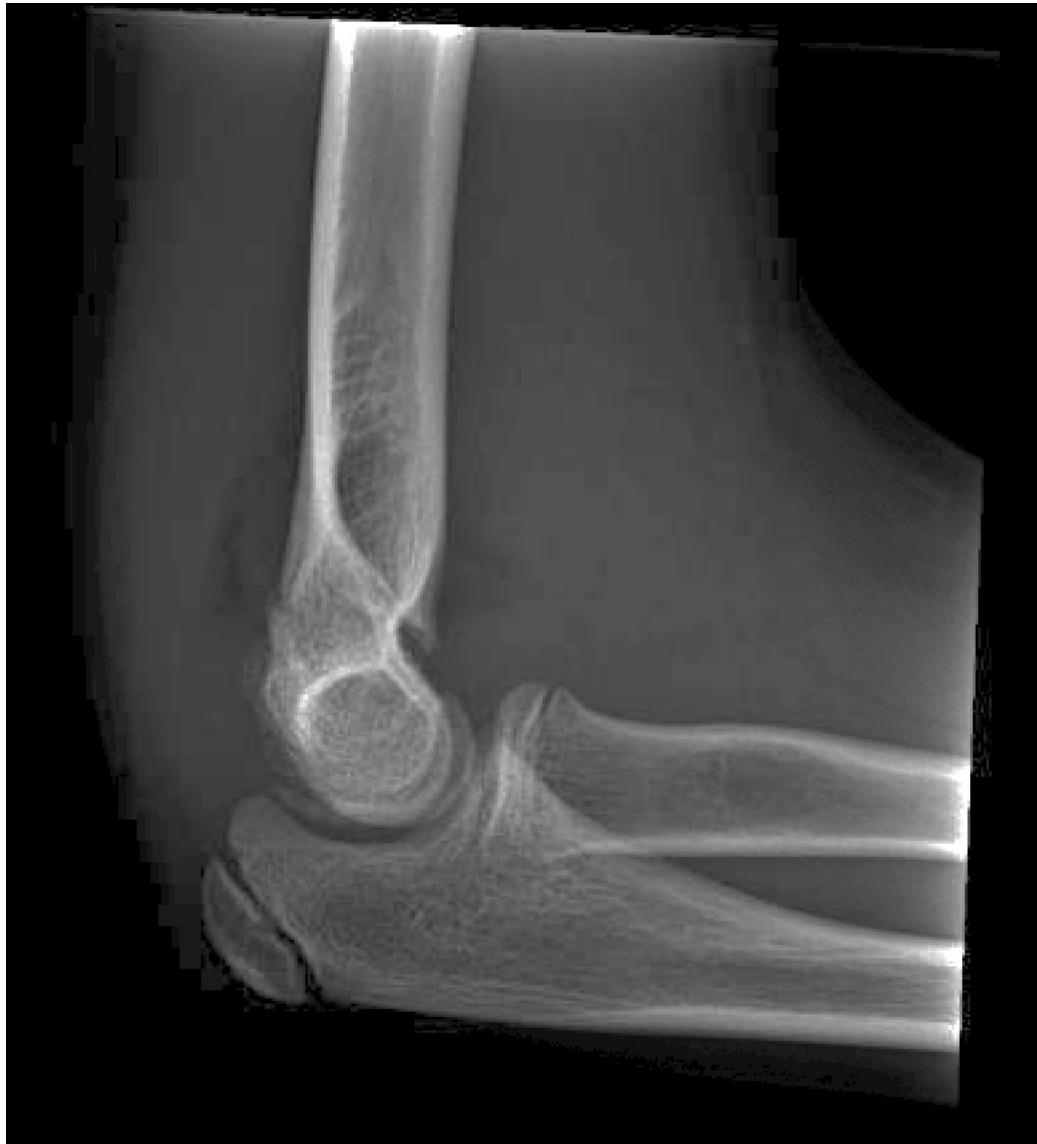

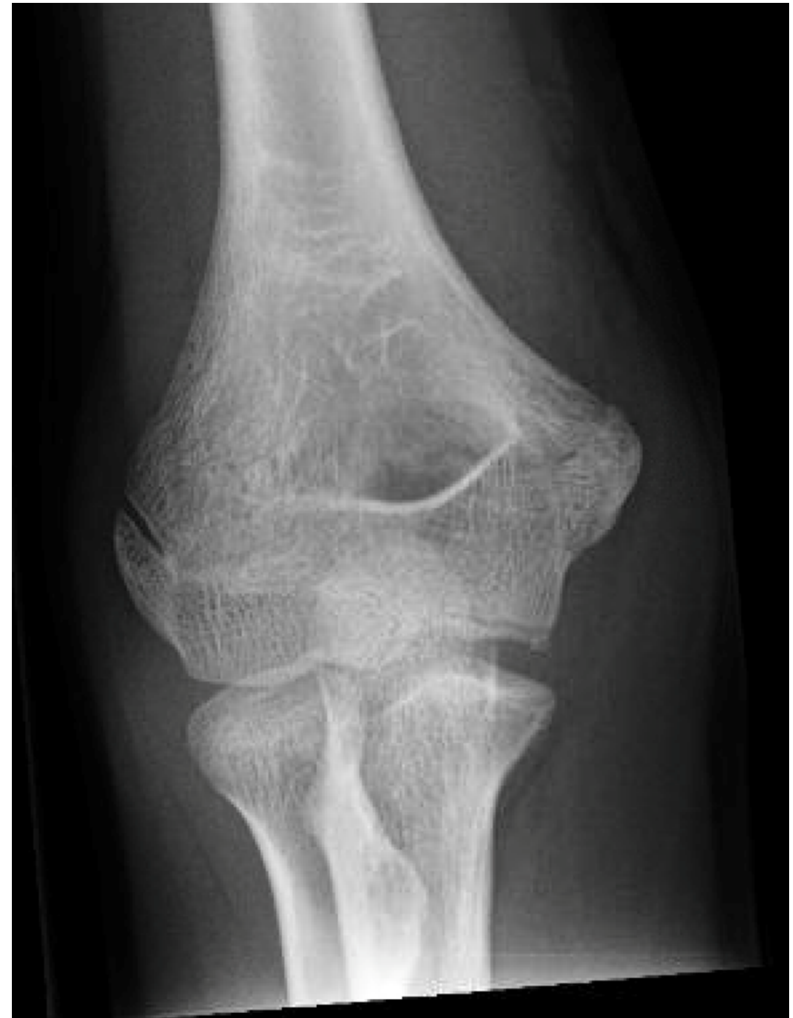

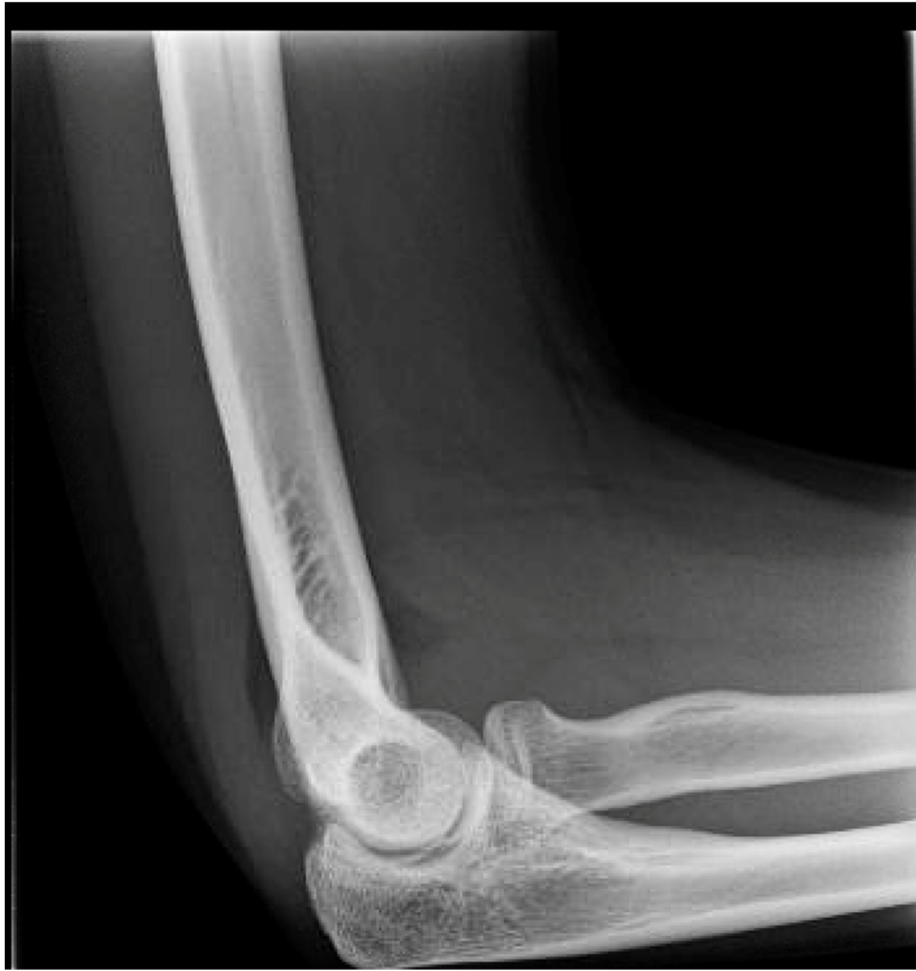

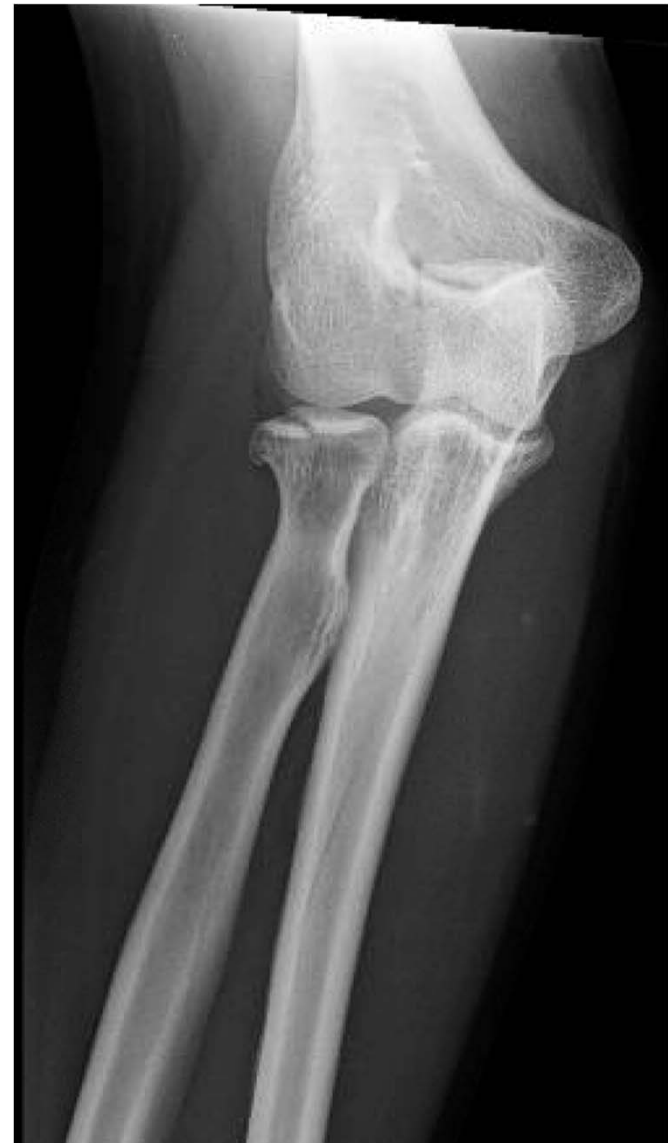

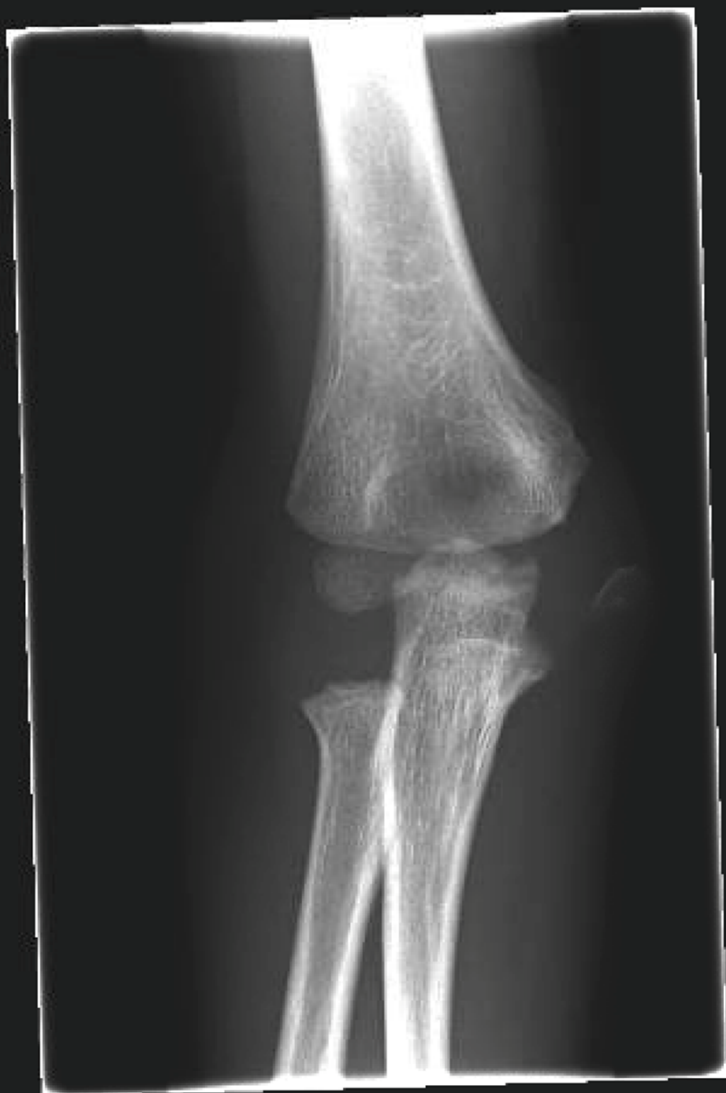

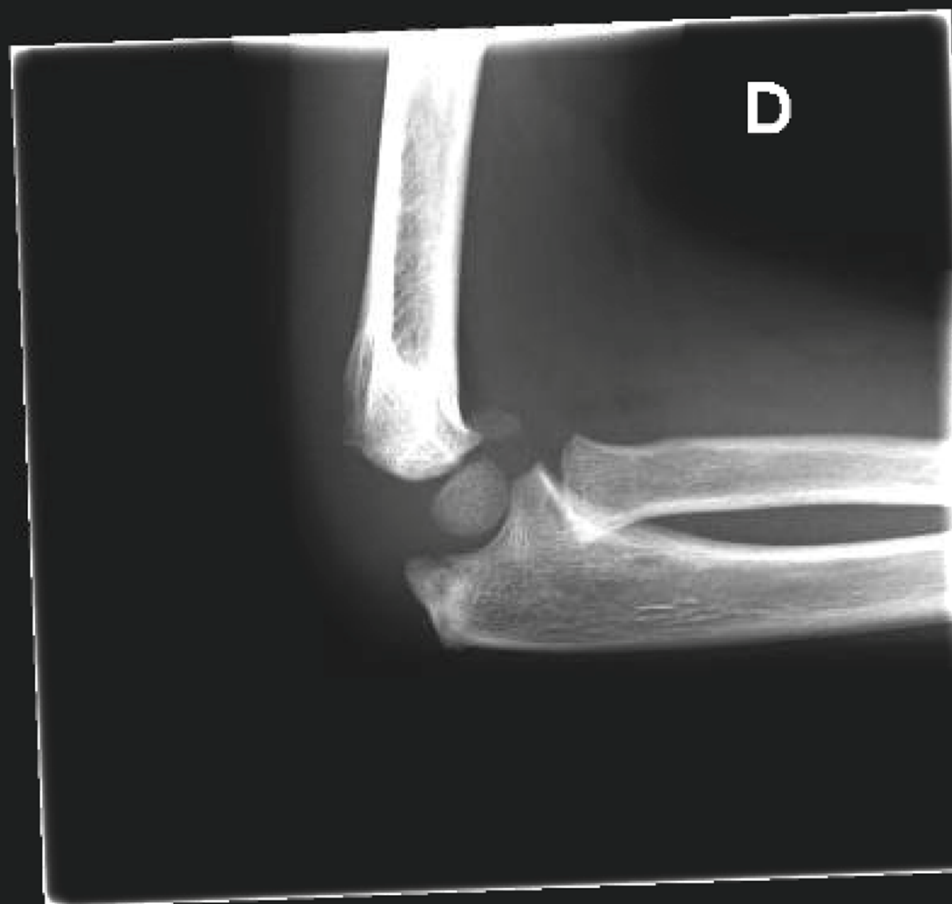

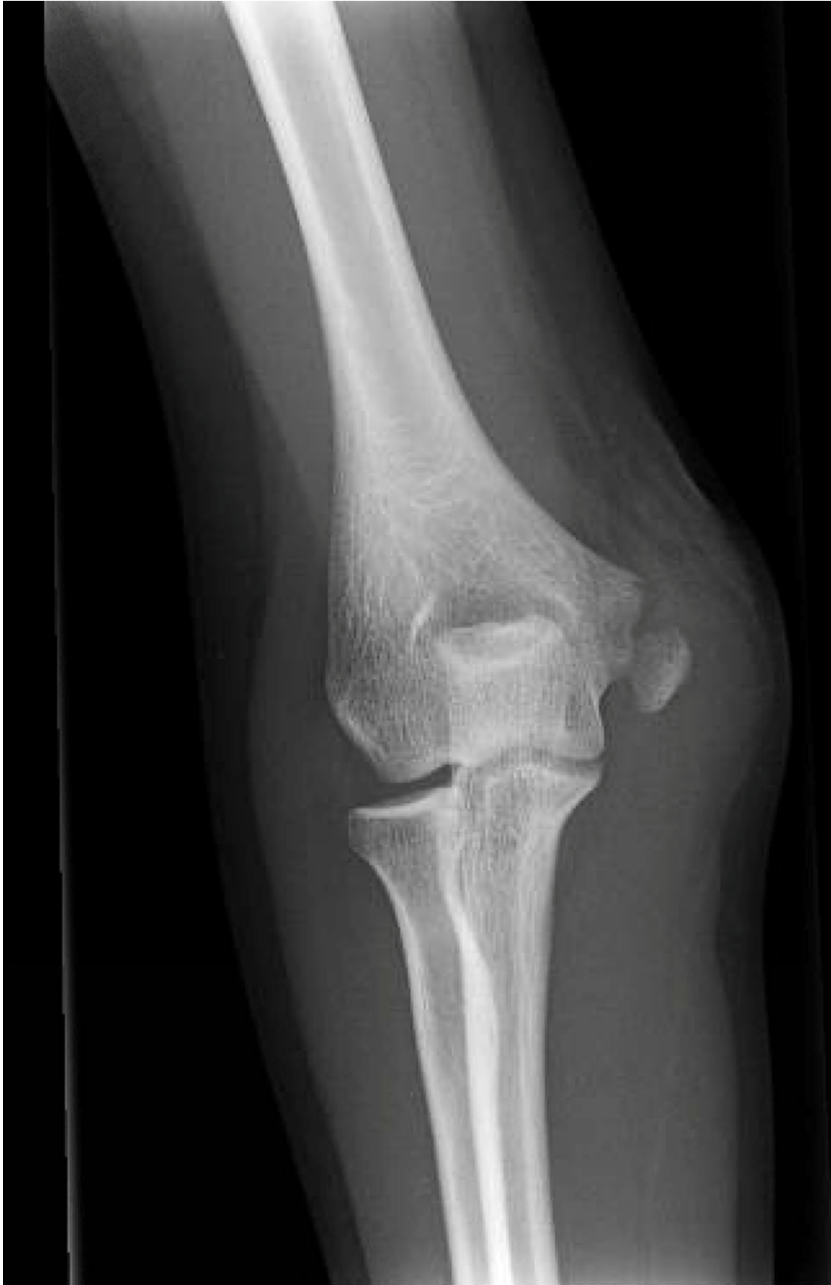

D

