

Cas 5

Homme 38 ans.

01-2019 lombalgies et douleurs pelviennes, asthénie.

04/2019 CT bassin lésion lytique infracentimétrique de la branche ischio-pubienne.

09/2019 Un examen FDG-PET montre une anomalie à l'épaule droite.

Une IRM de cette épaule droite asymptomatique est réalisée.

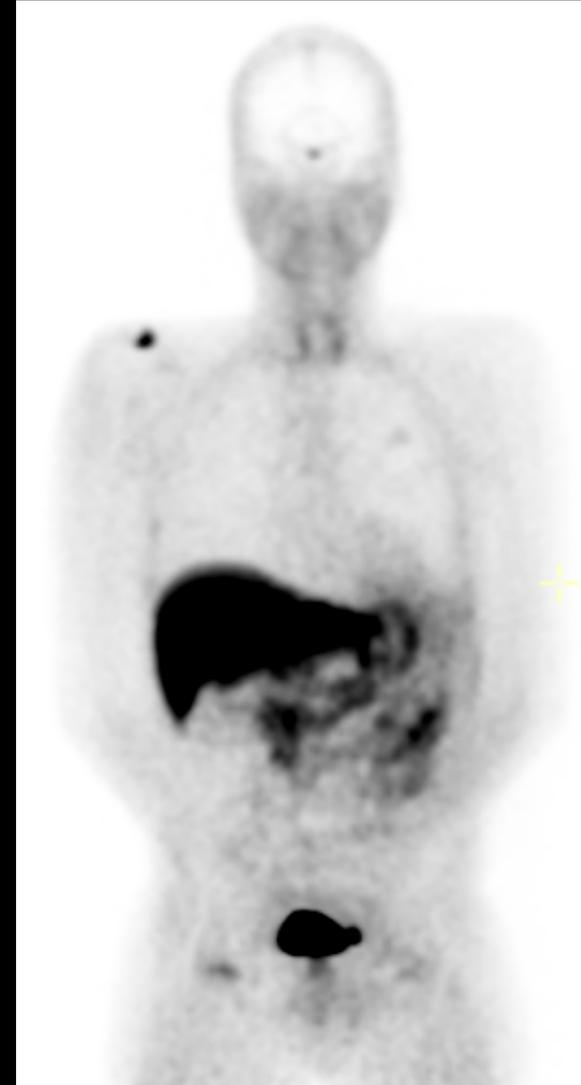

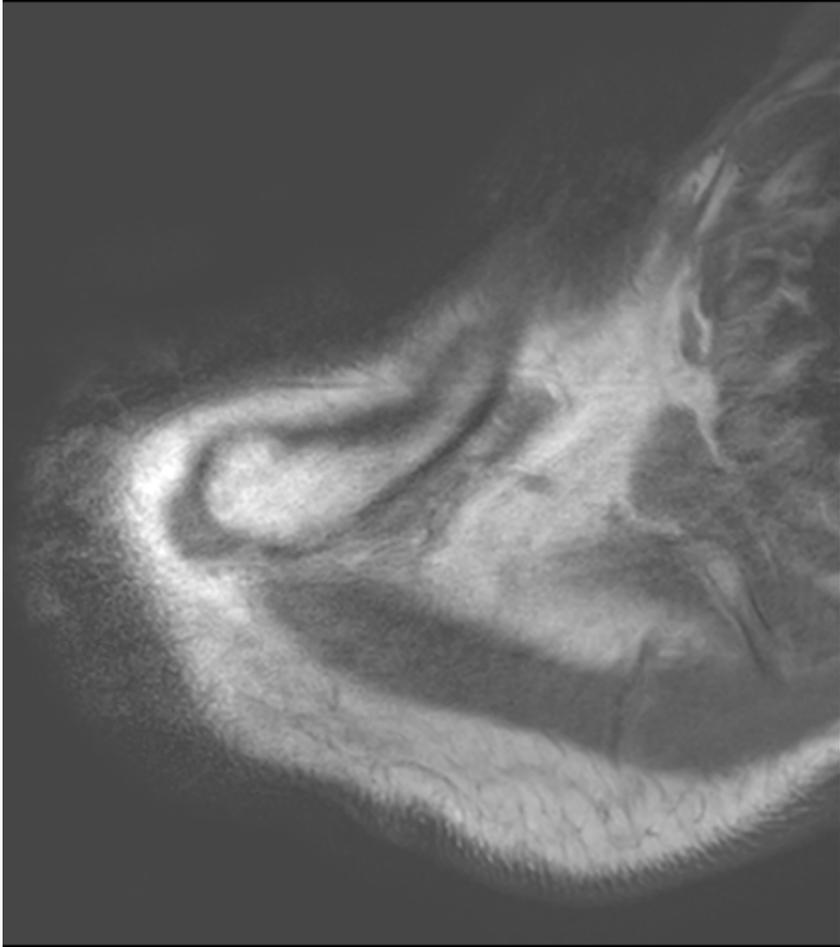

SE T1

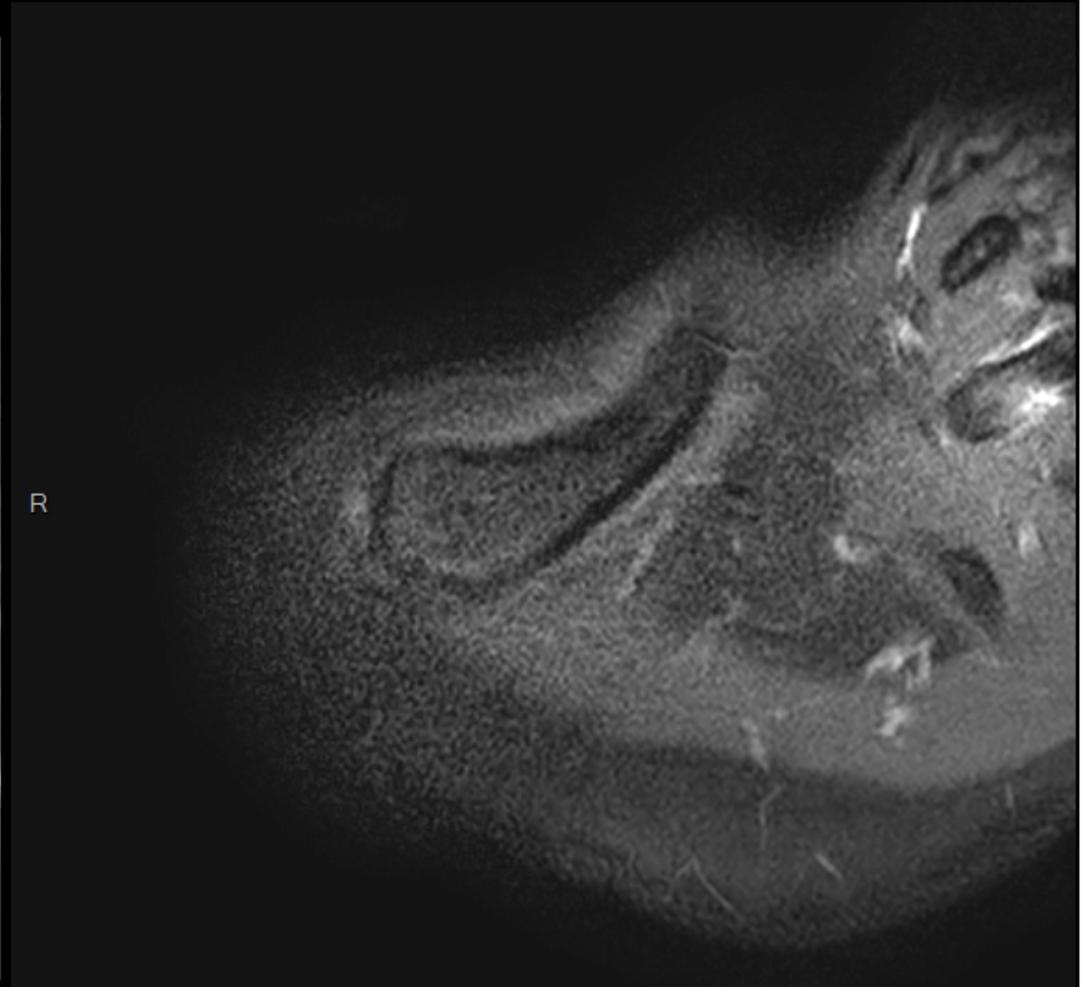

DF fs



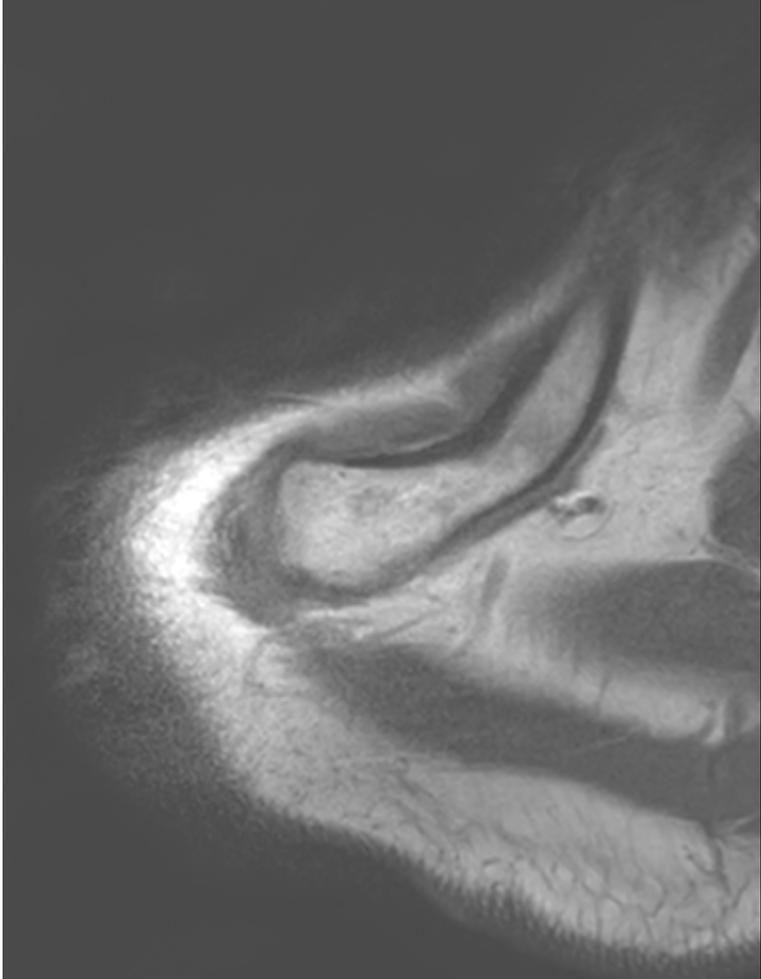

SE T1

P



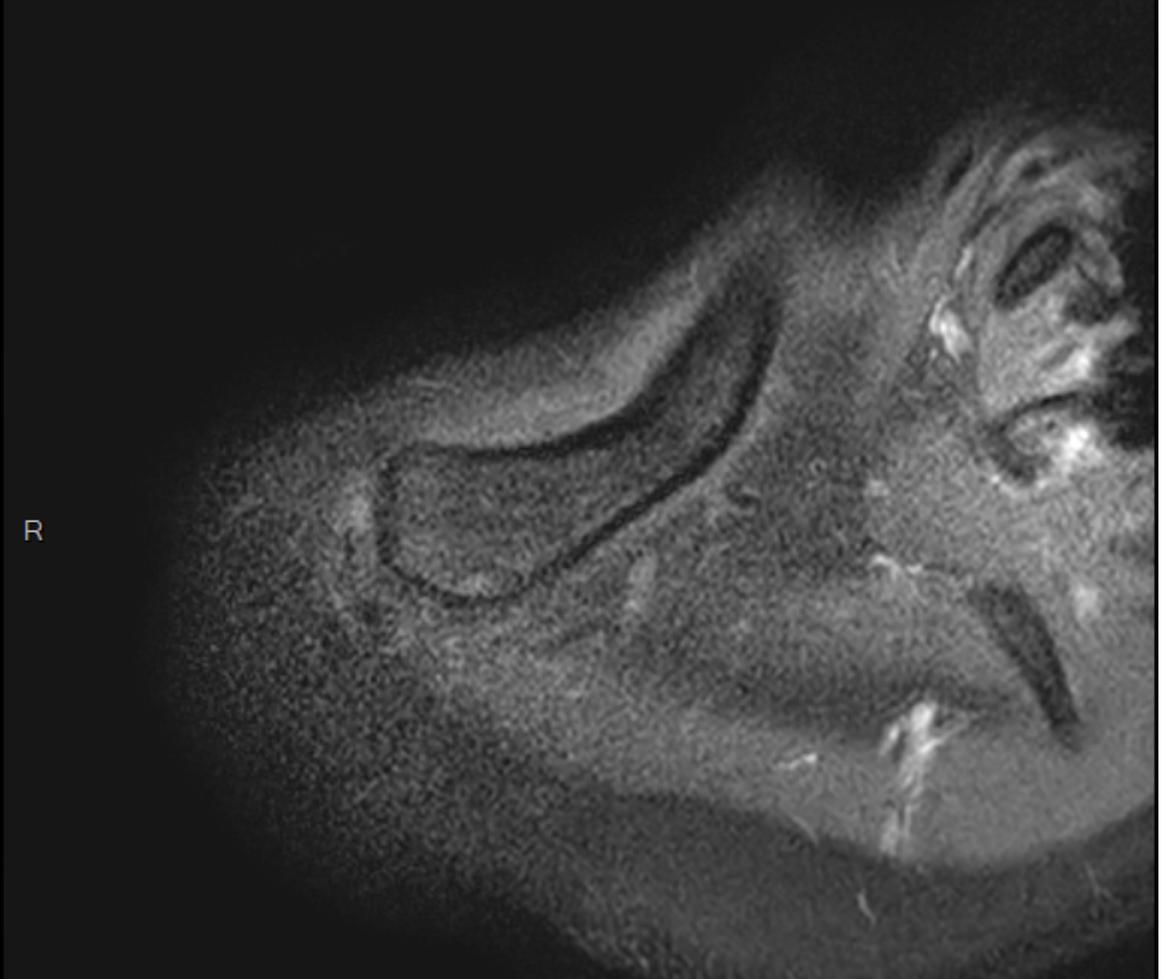

R

DF fs

P



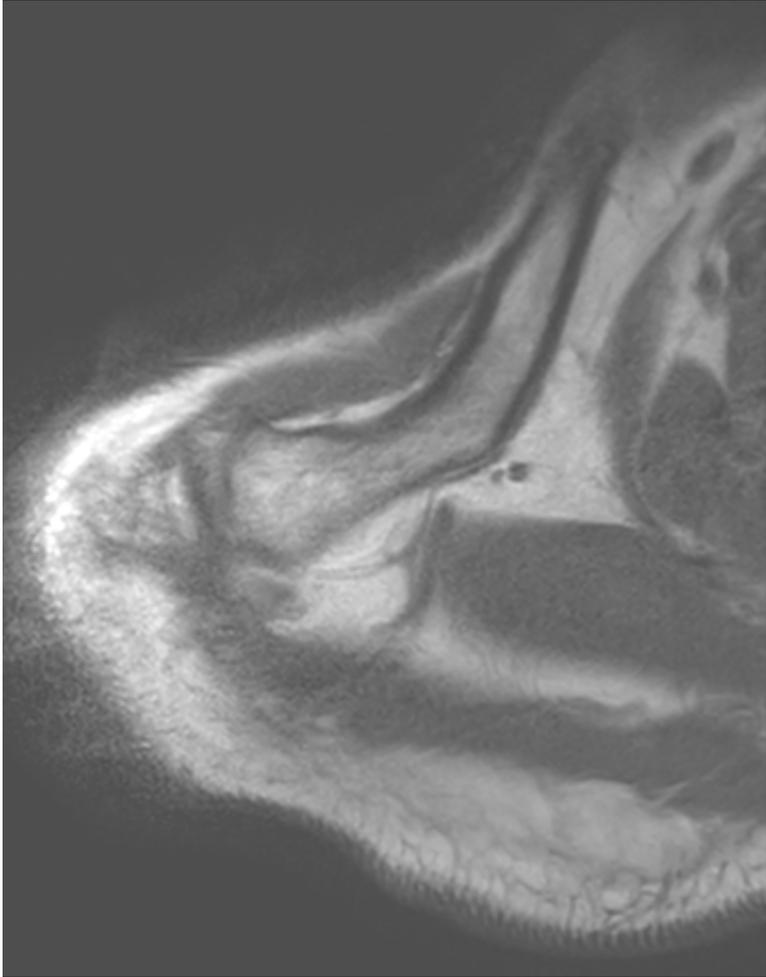

SE T1



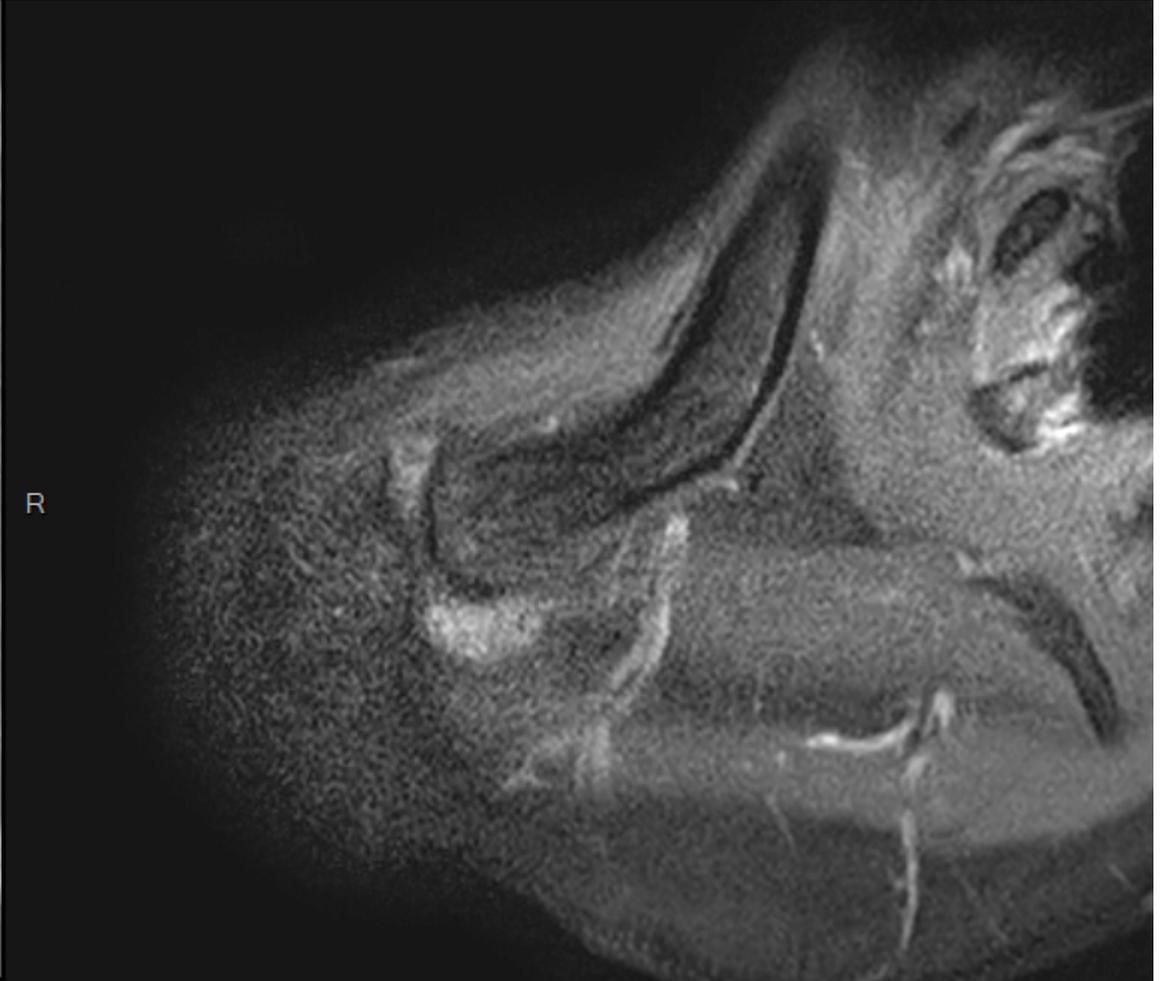

DF fs

R

P

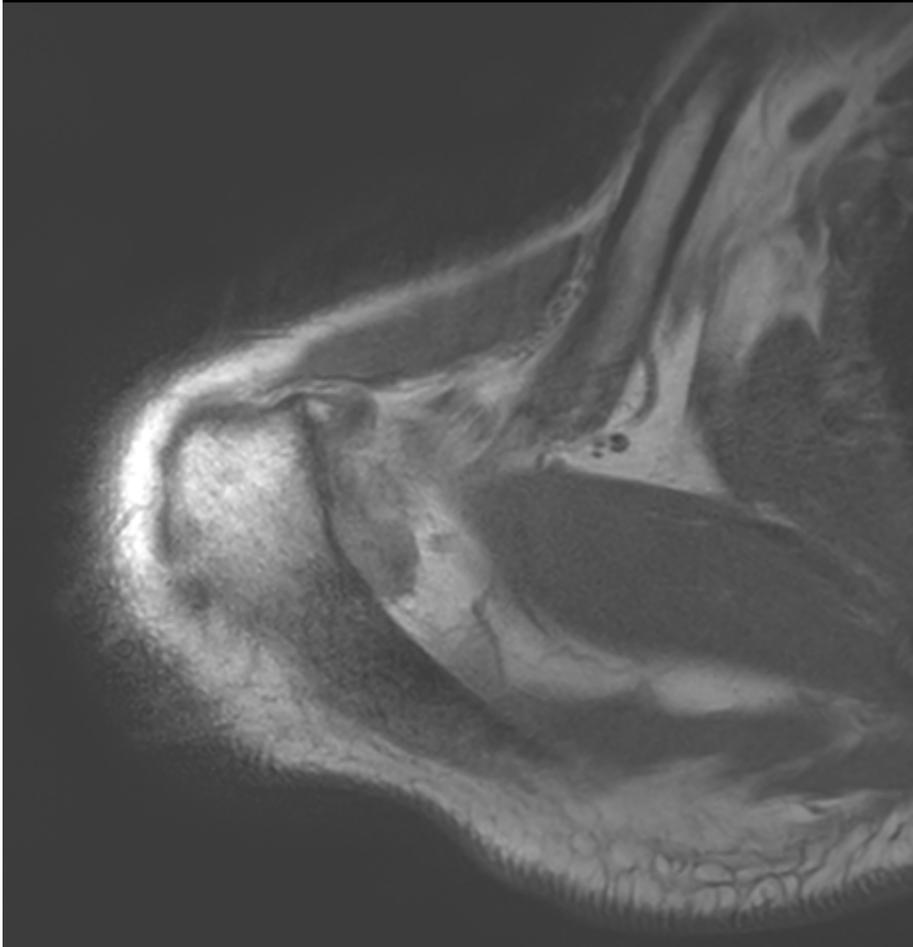

SE T1

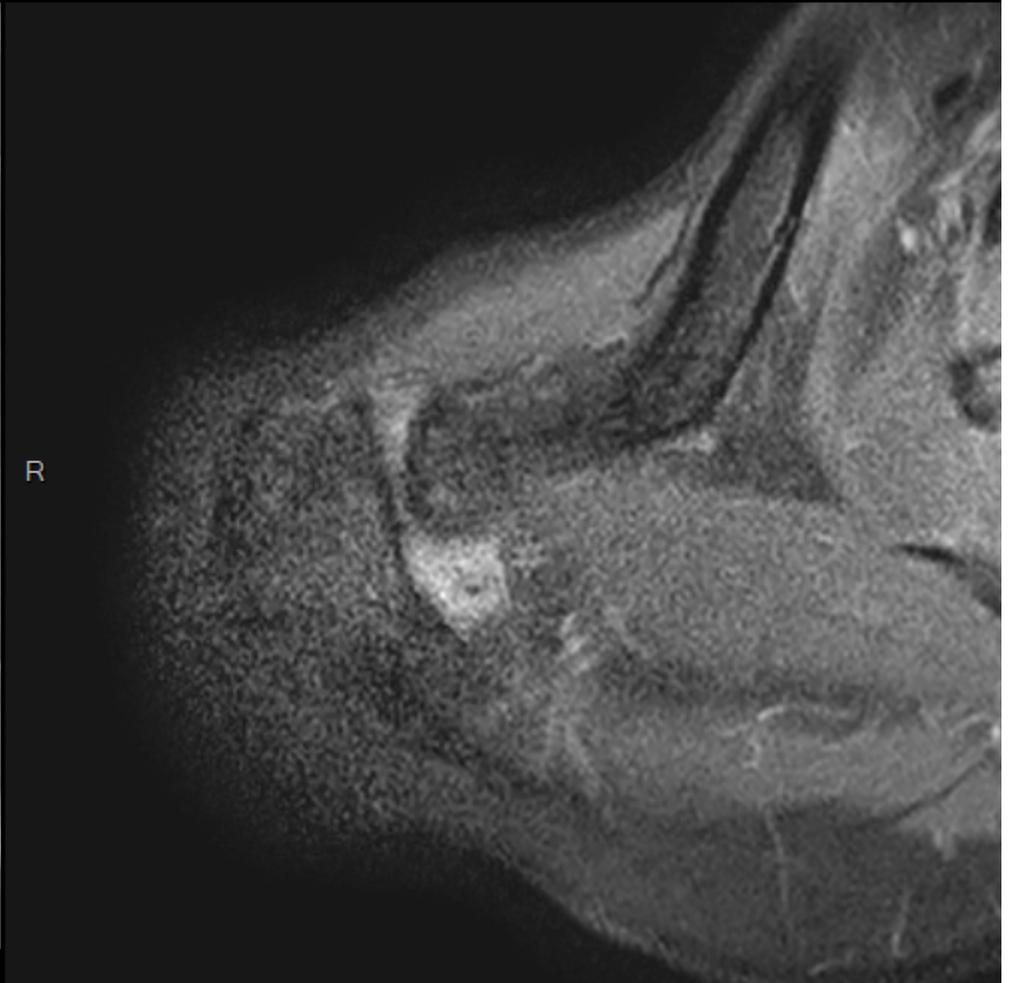

DF fs

R



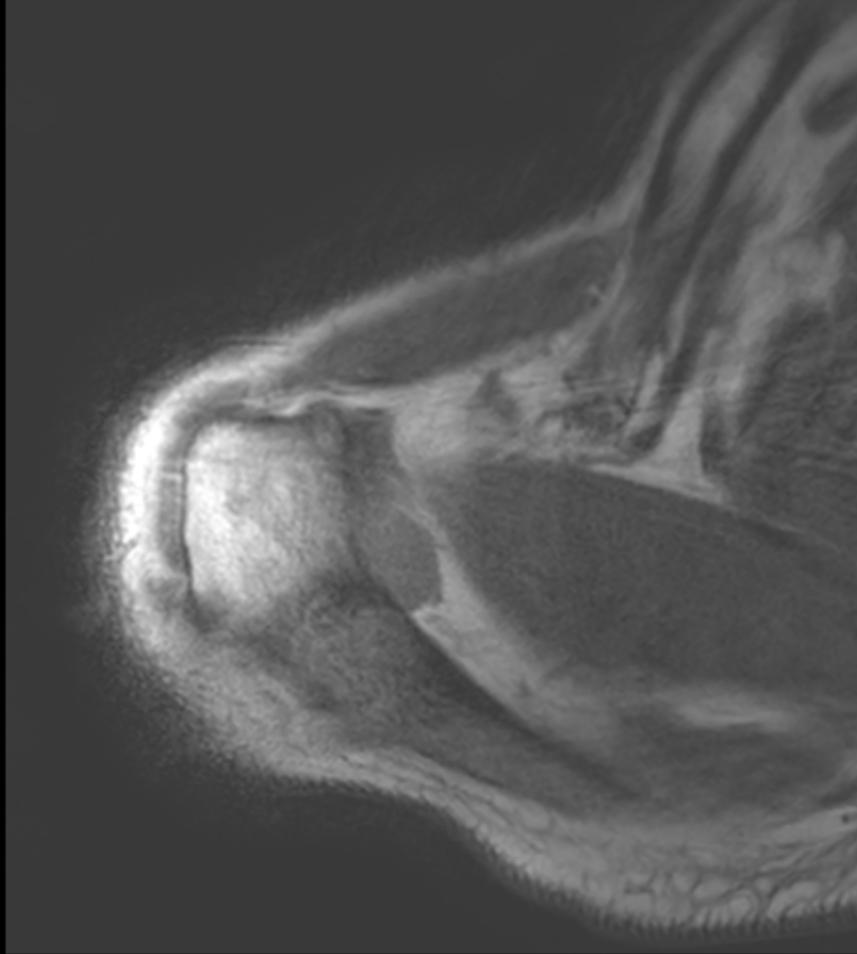

SE T1



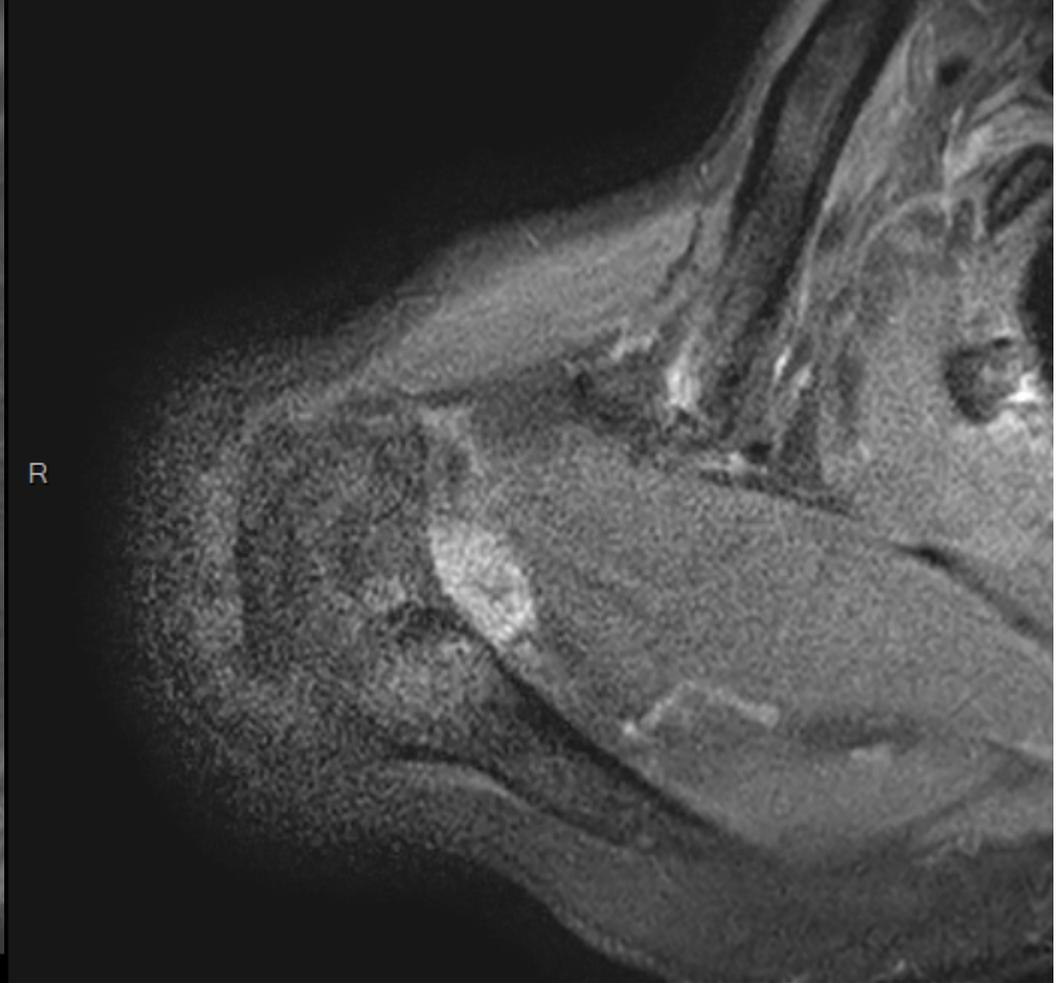

R

DF fs

P



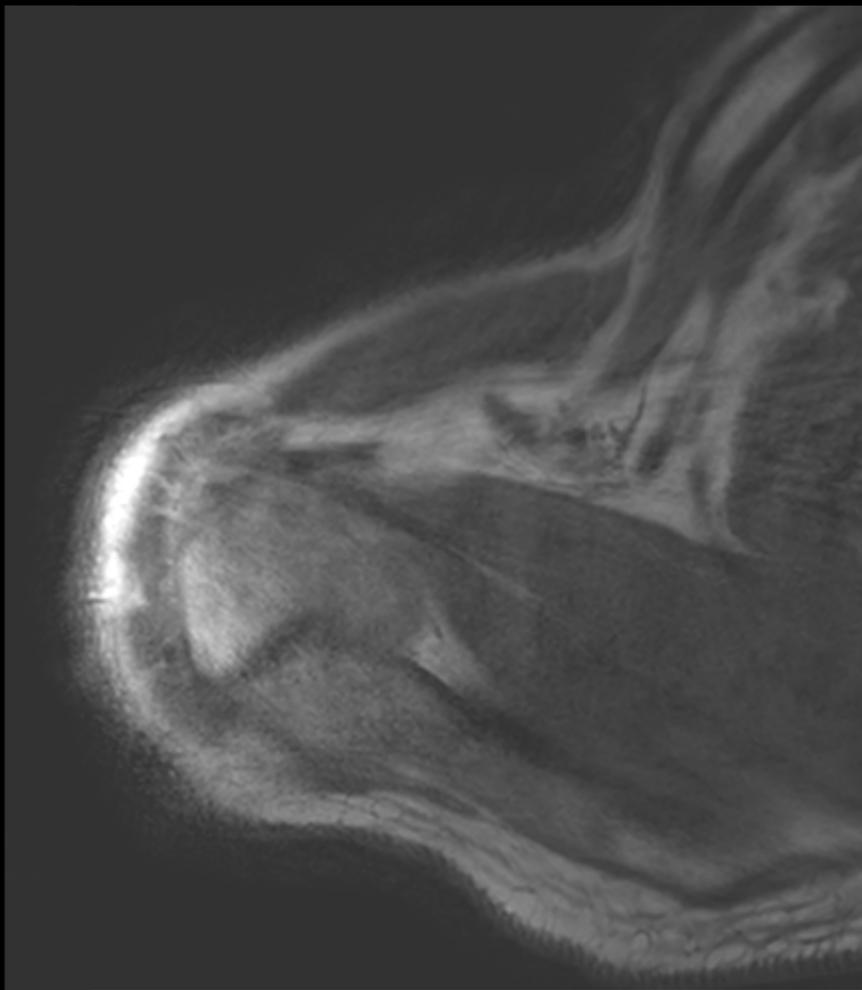

SE T1

P



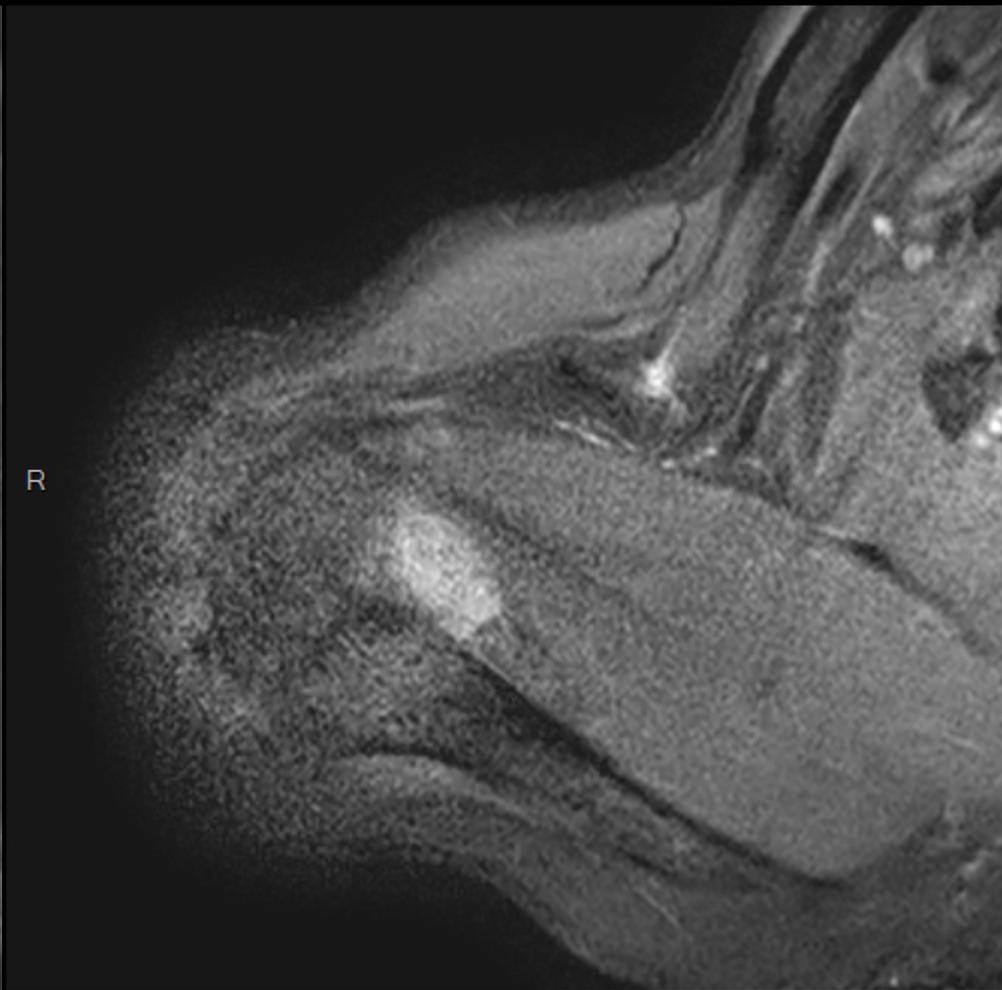

R

DF fs

P



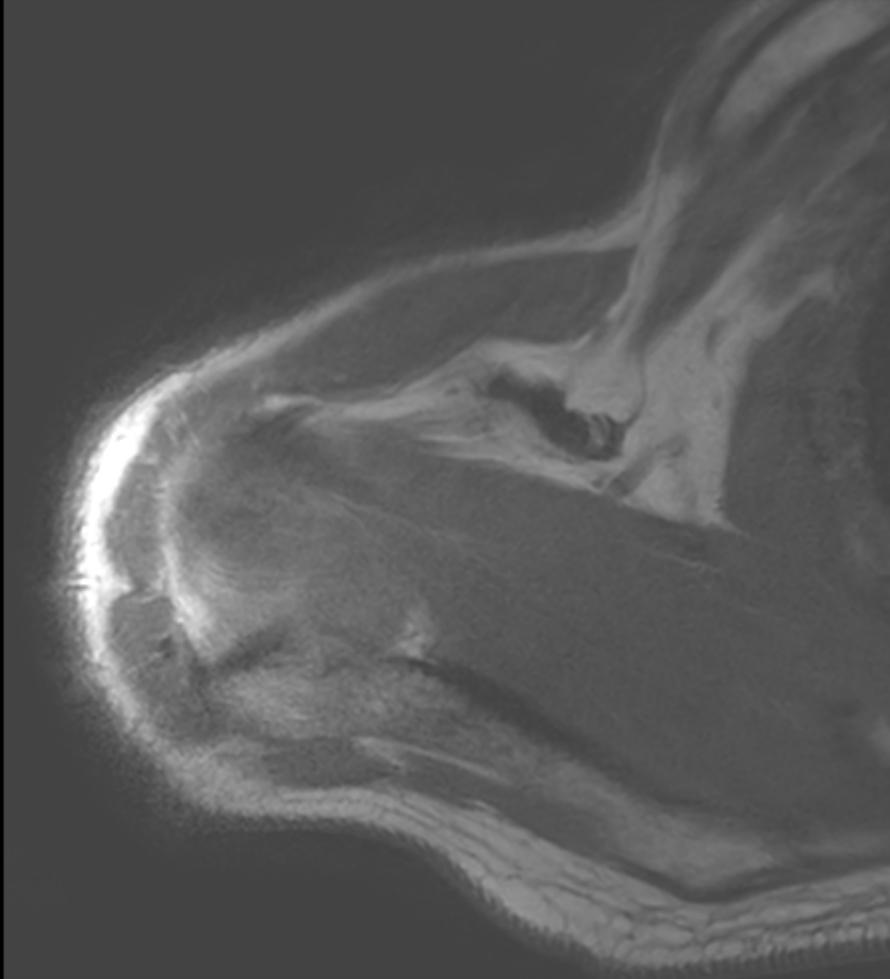

SE T1

T

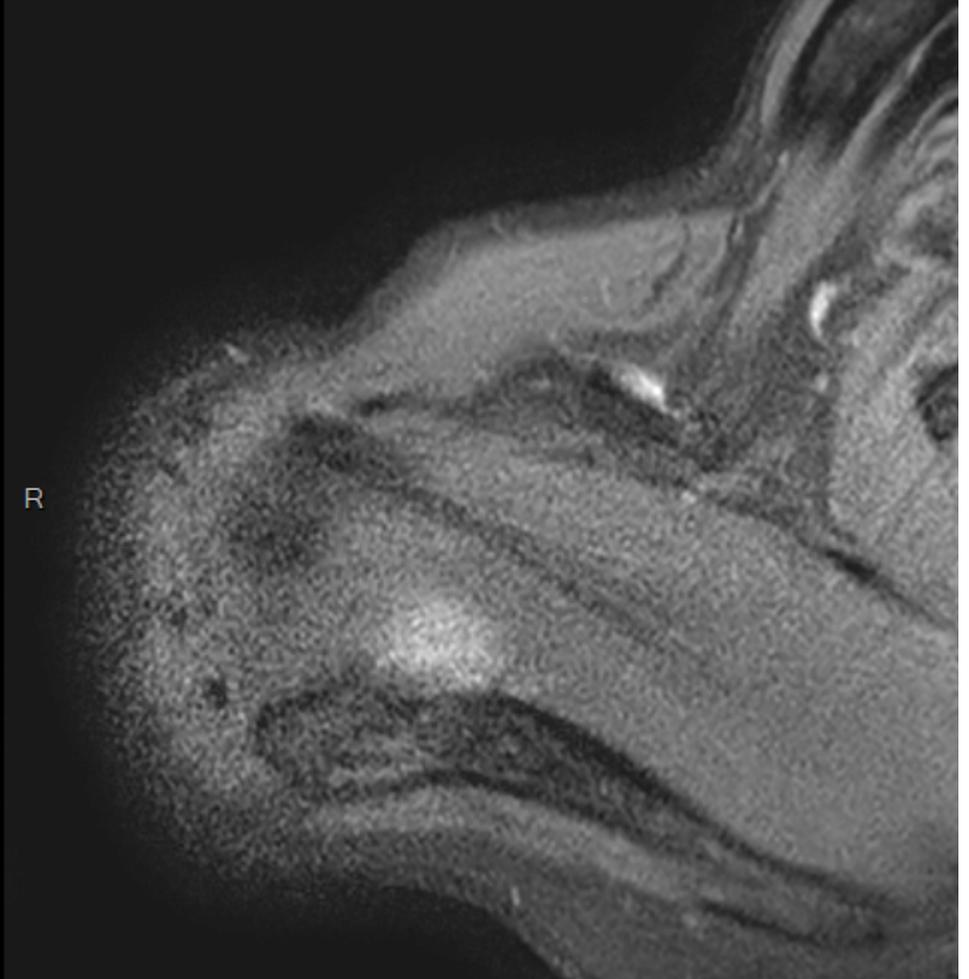

DF fs

P

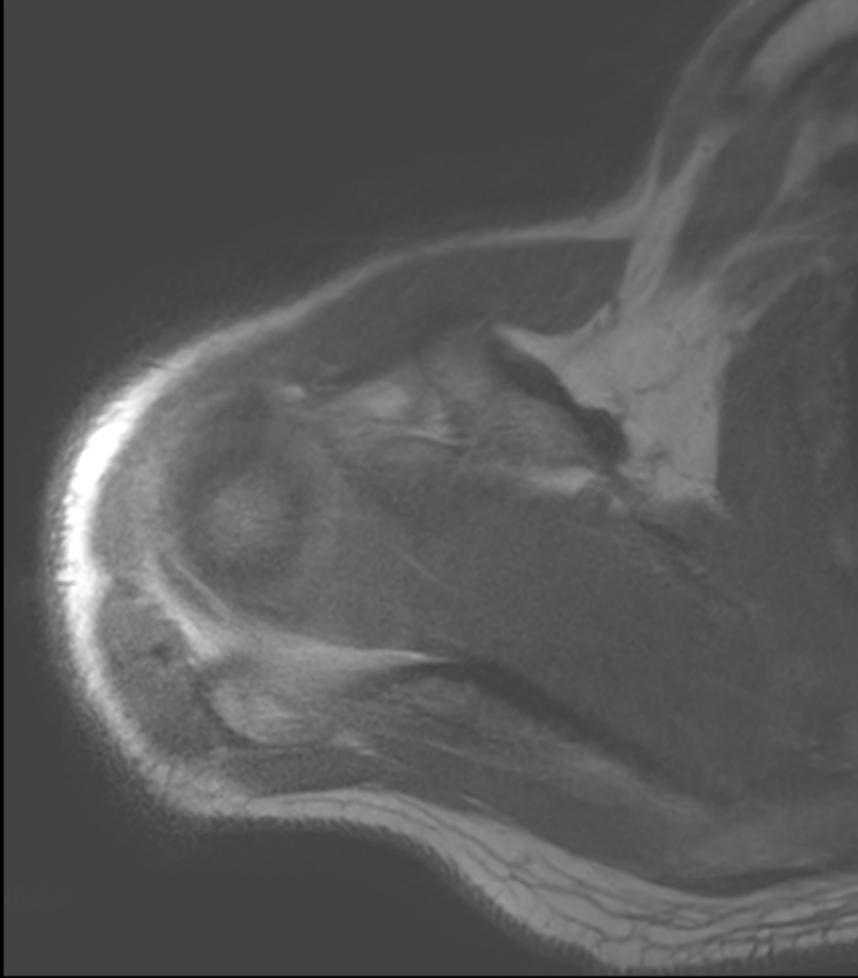

SE T1

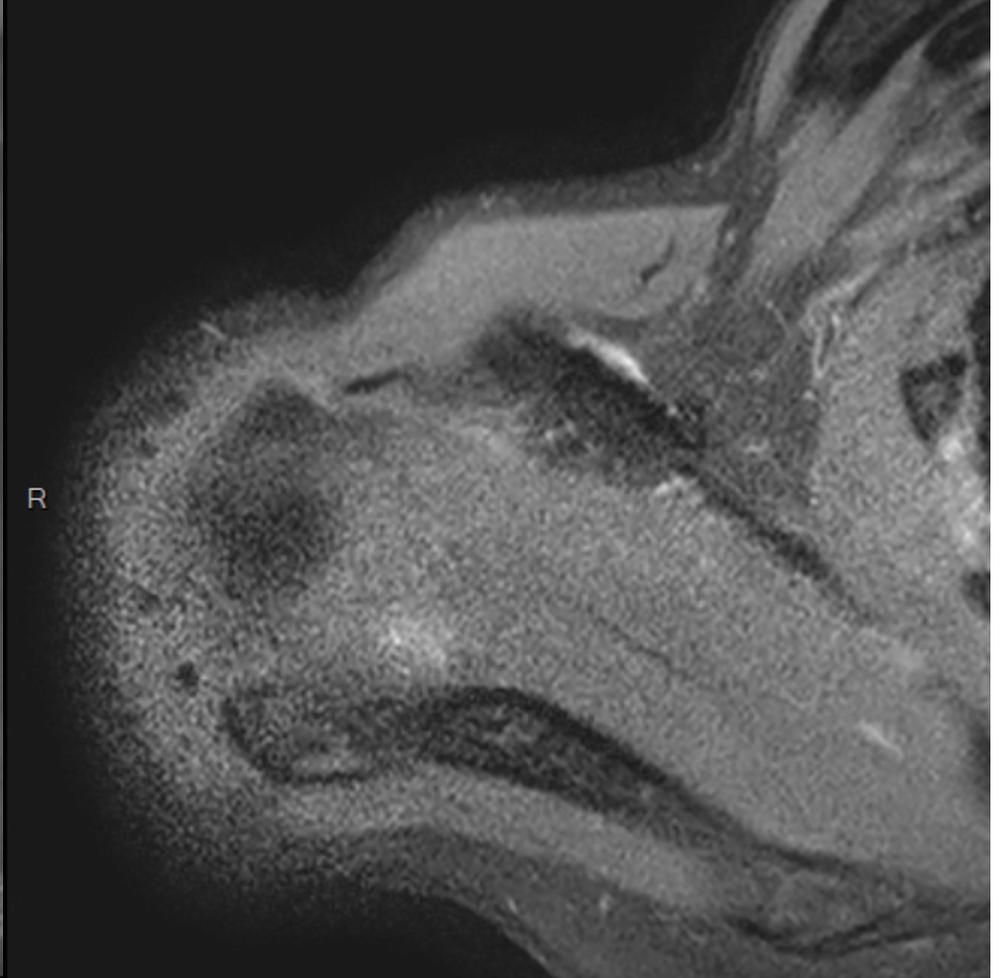

DF fs

P



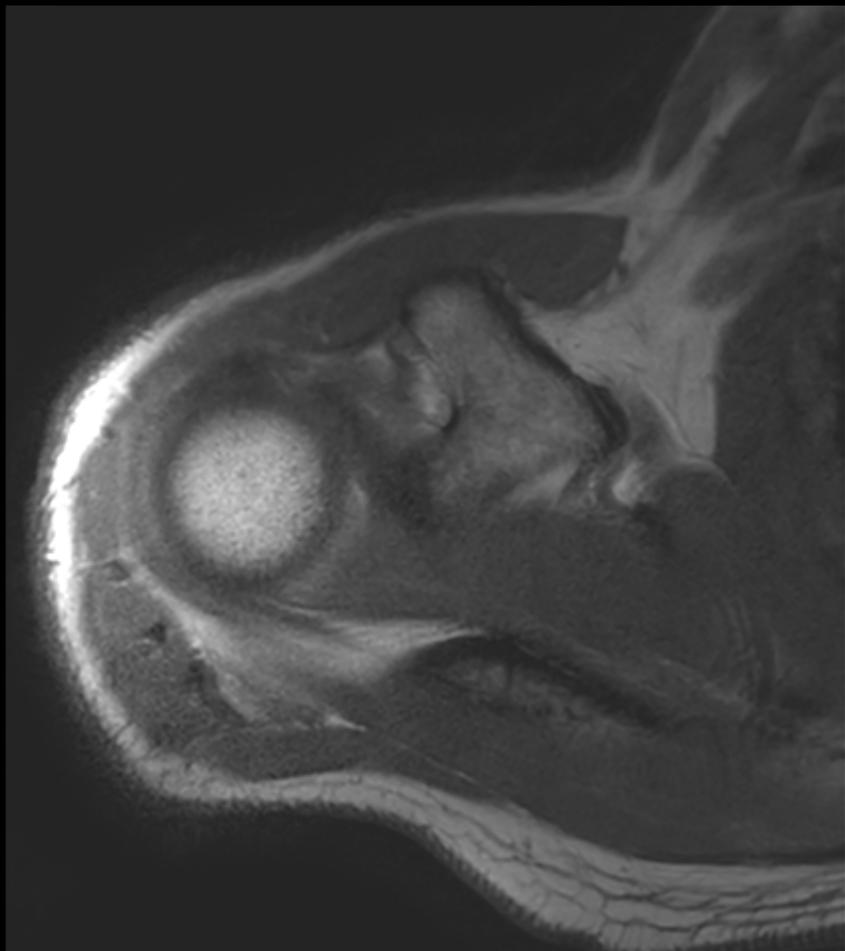

SE T1

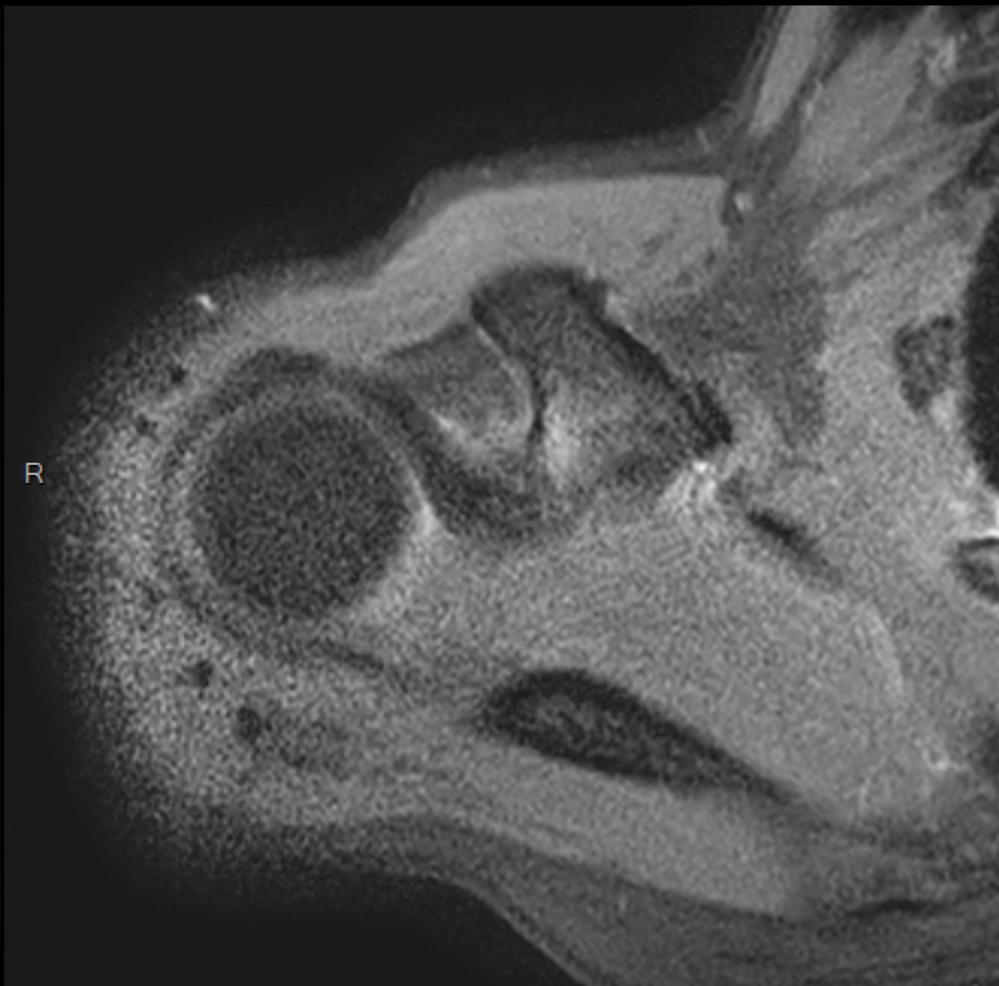

DF fs



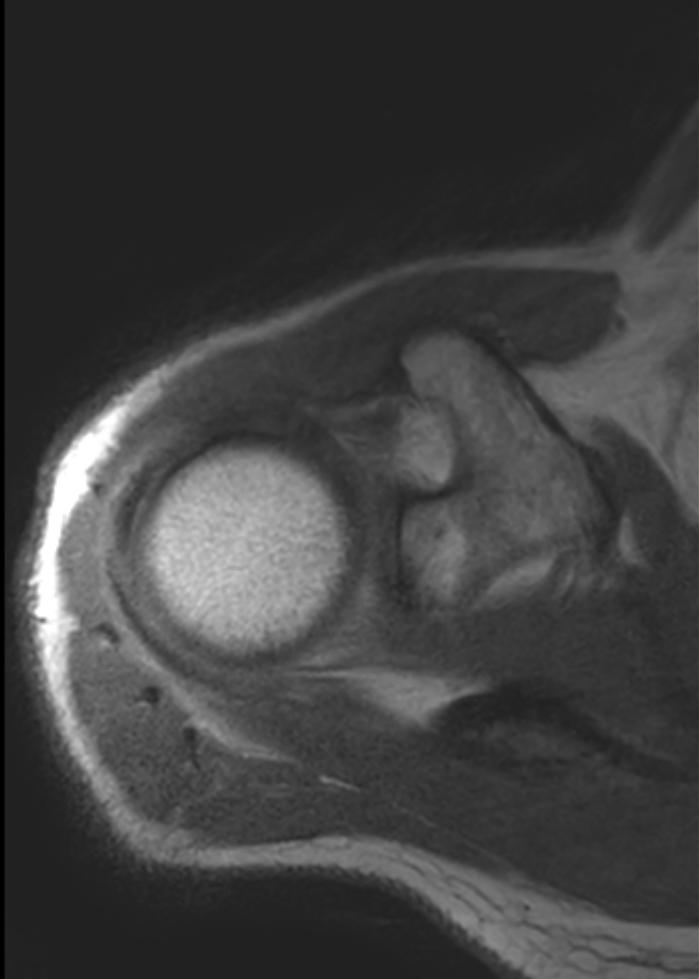

SE T1

P



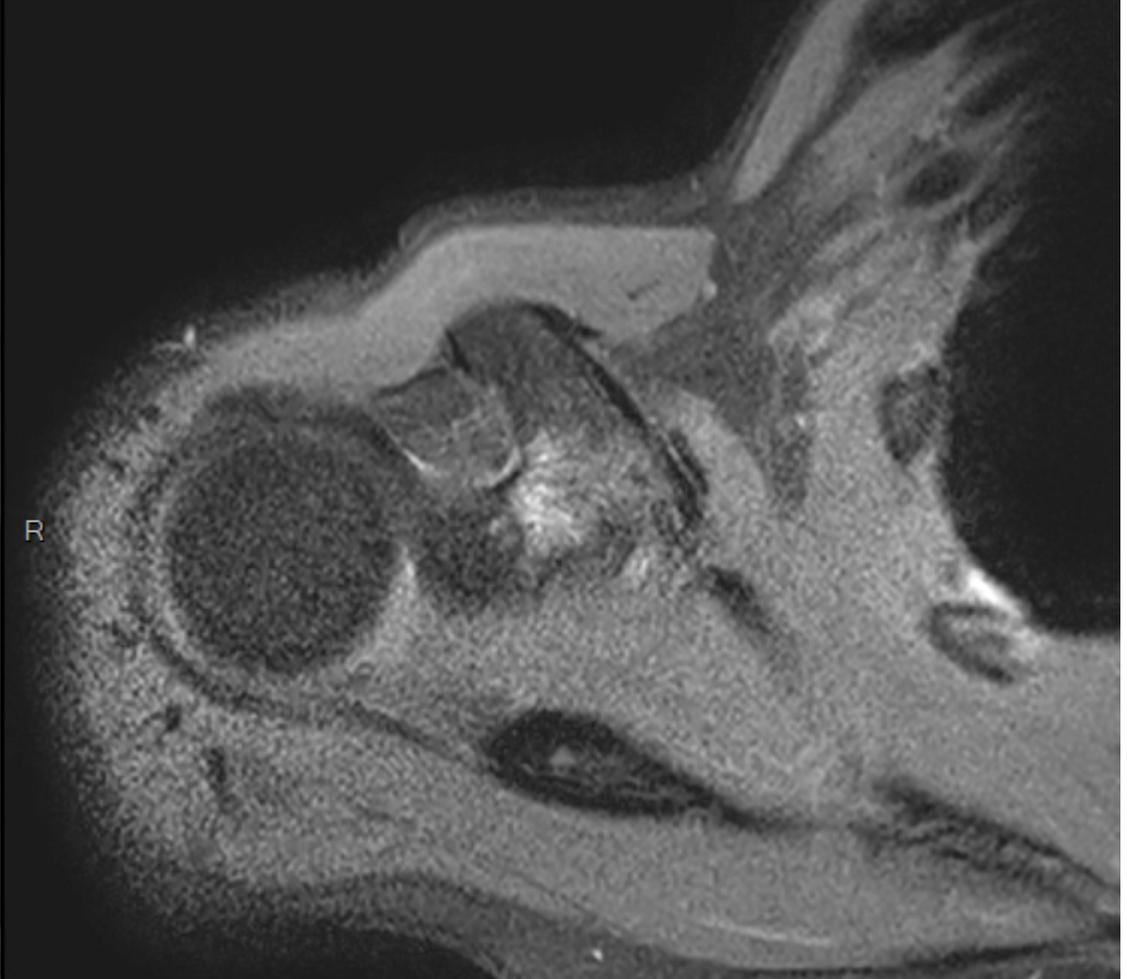

R

DF fs

P



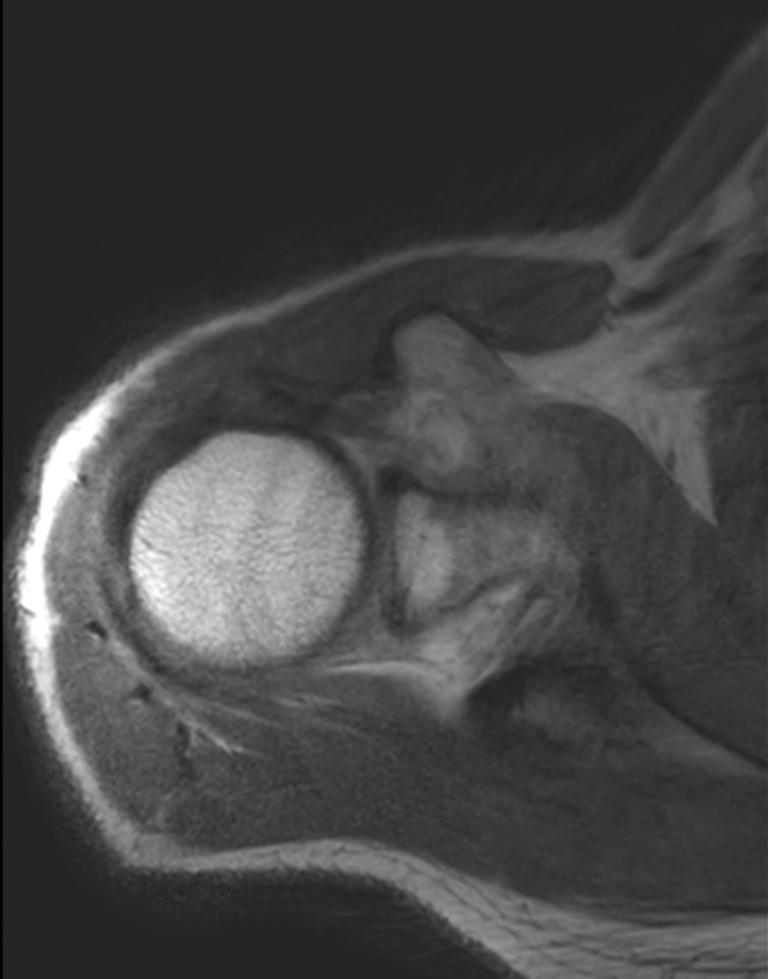

SE T1

P



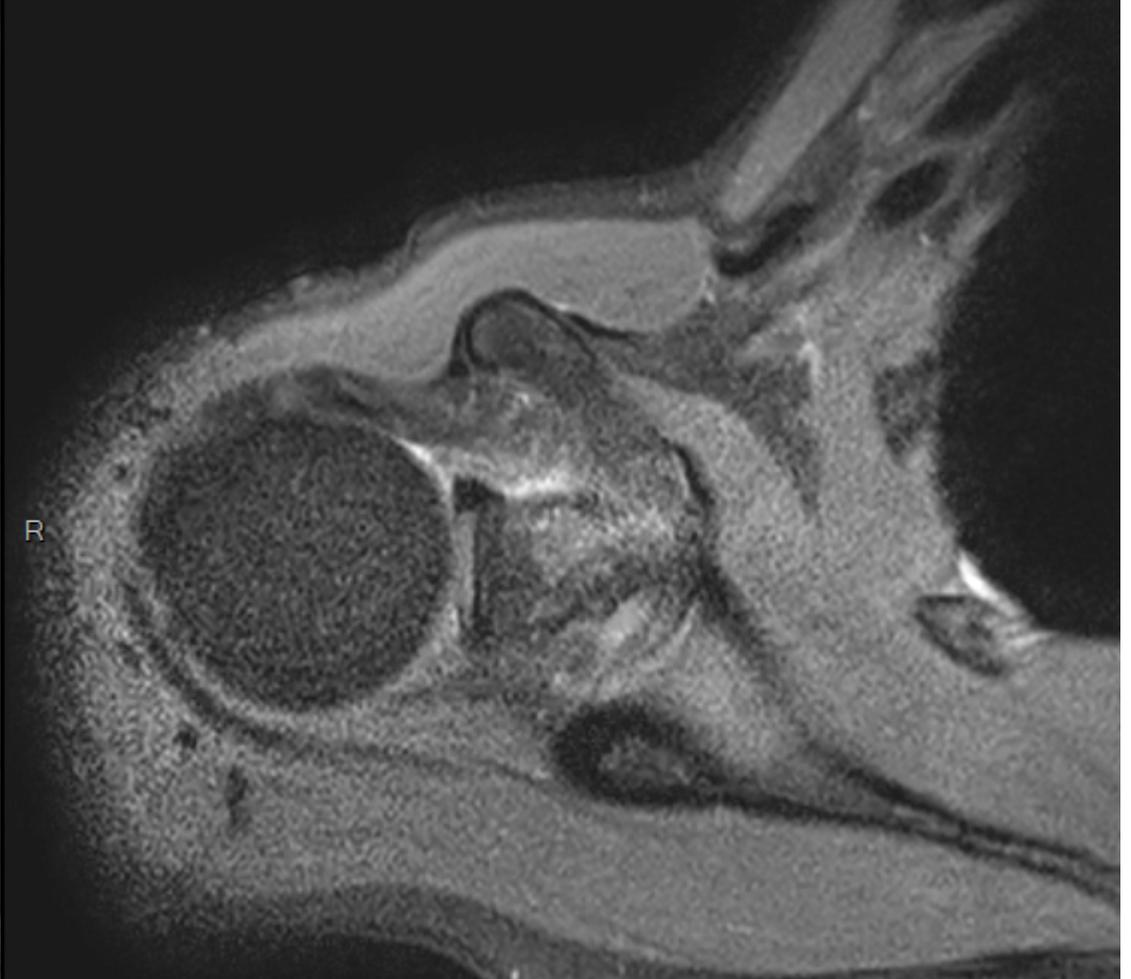

DF fs

P



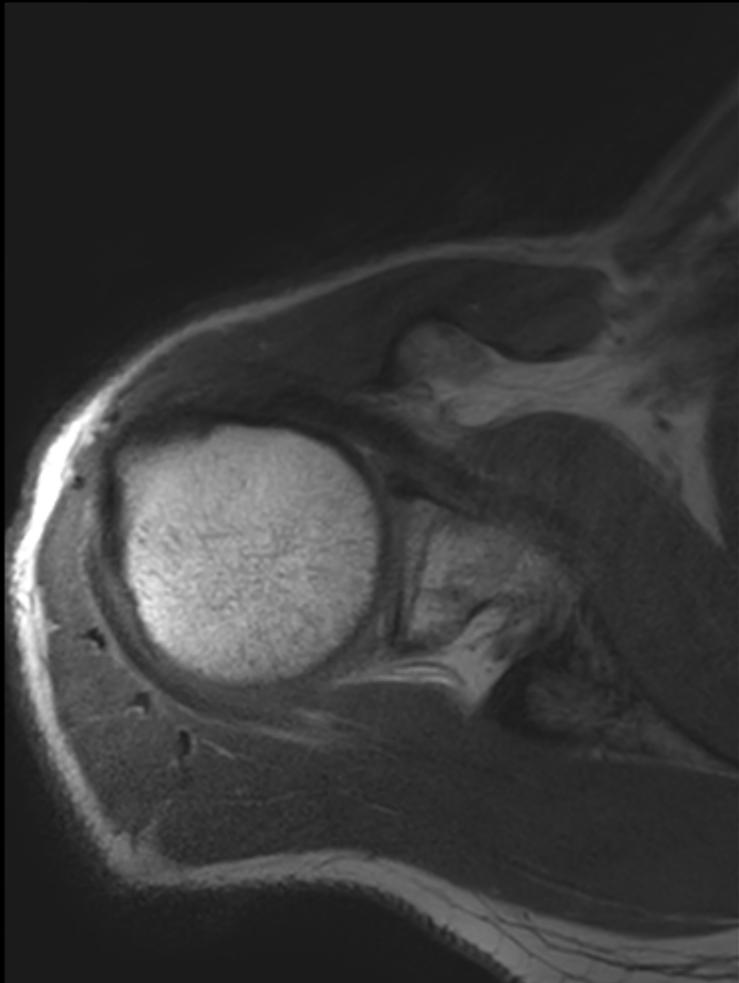

SE T1

P



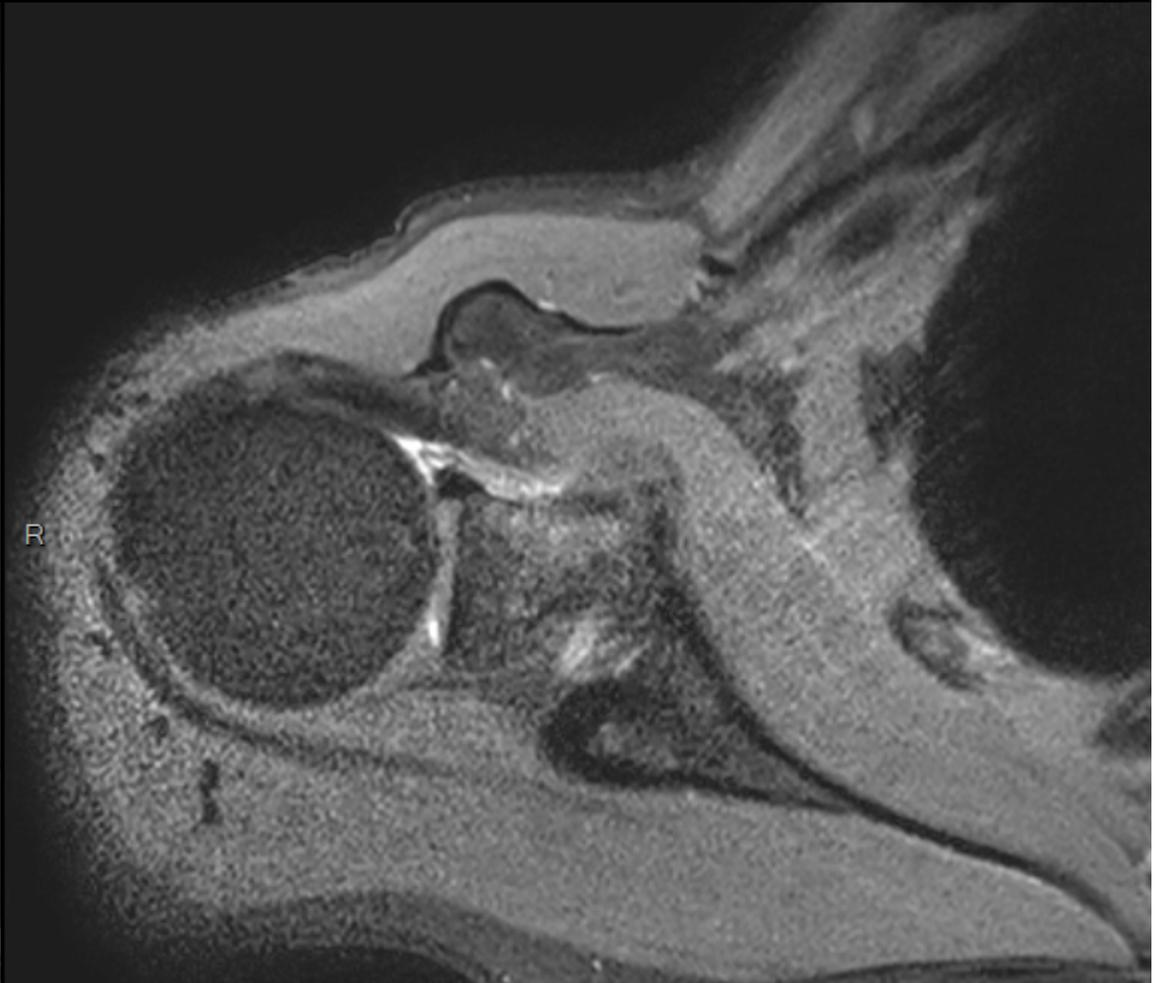

DF fs

P



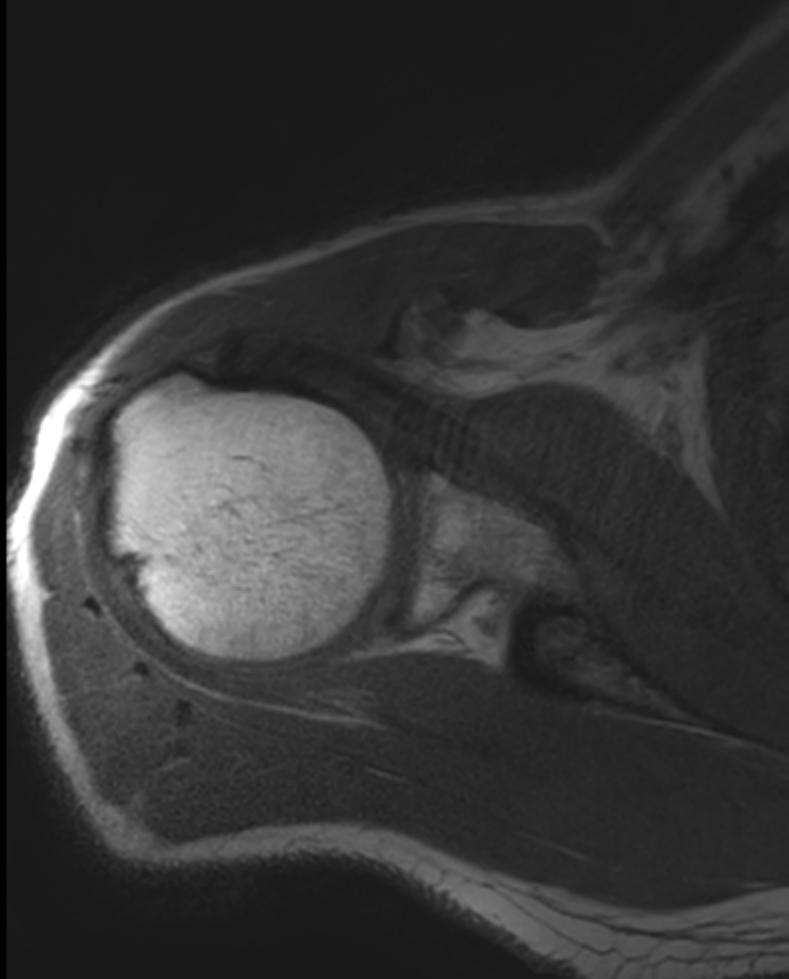

SE T1



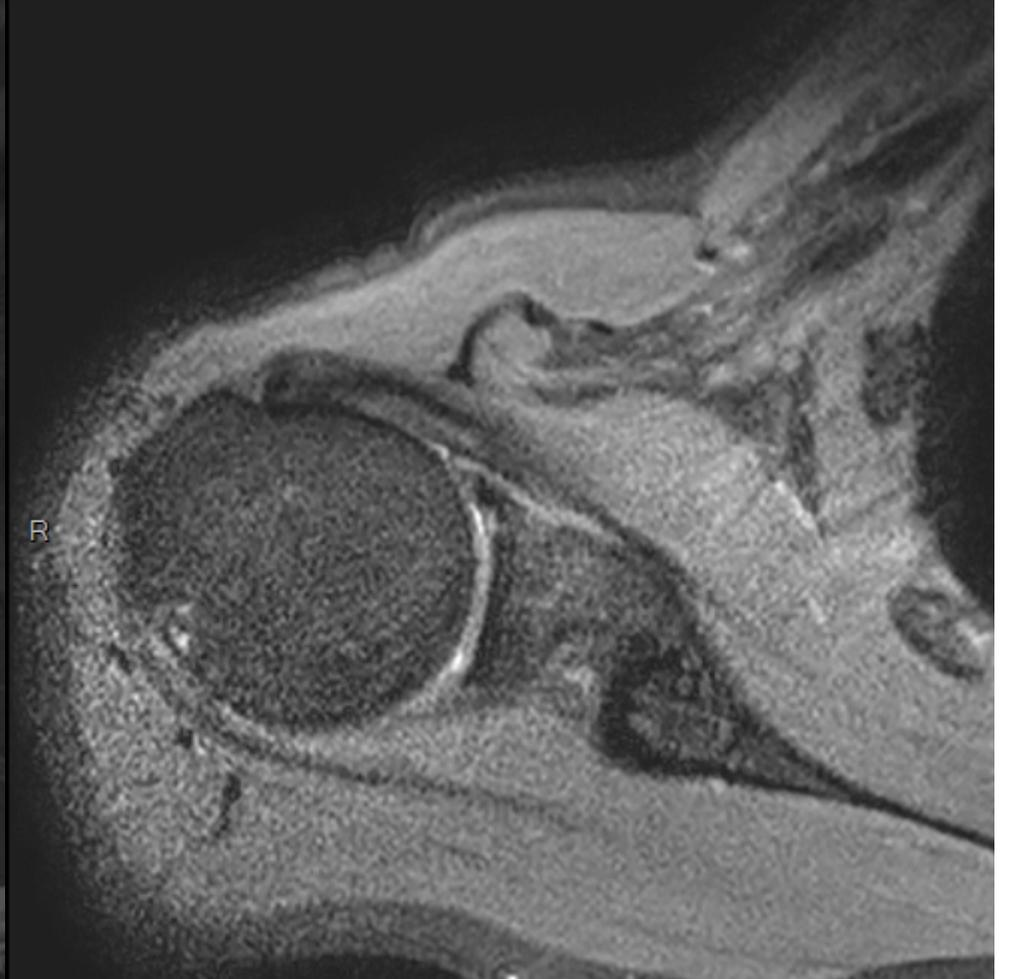

DF fs

r

P



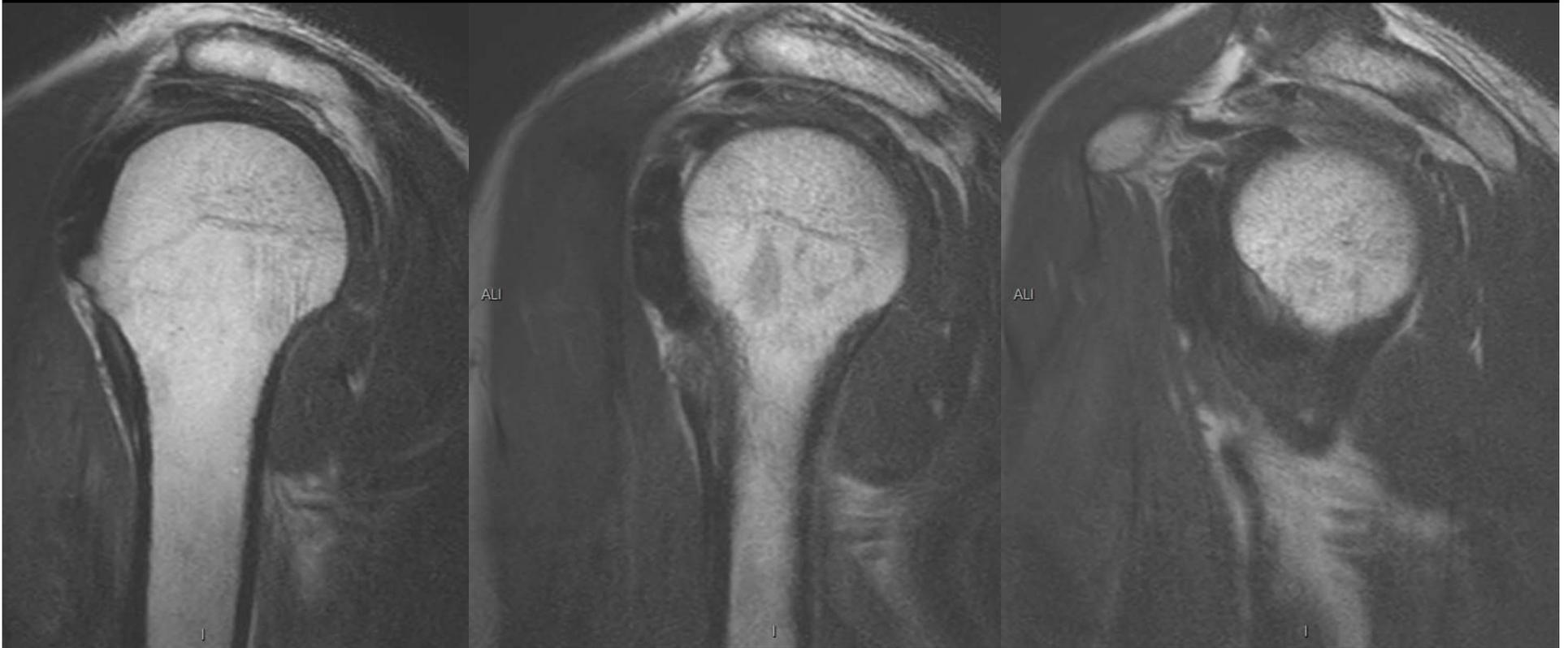

SE T2



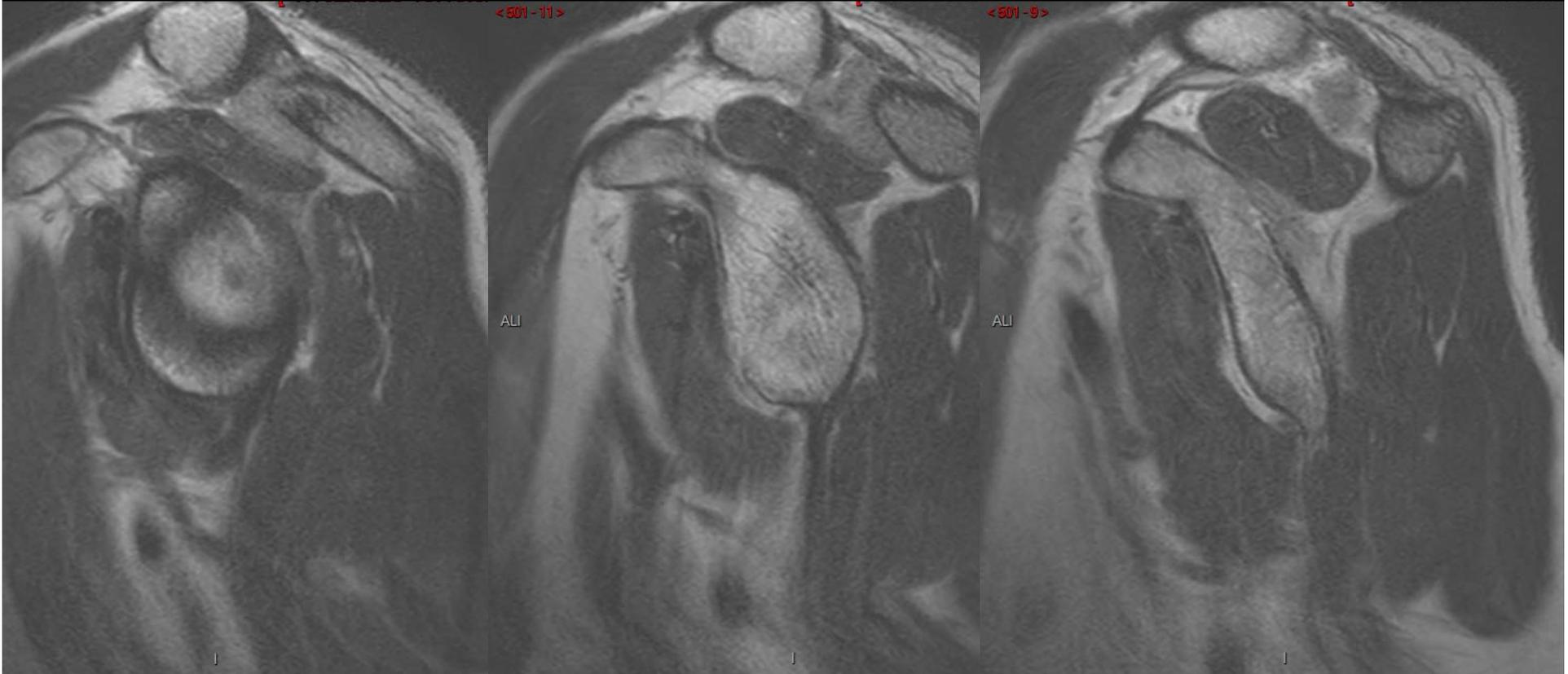

SE T2



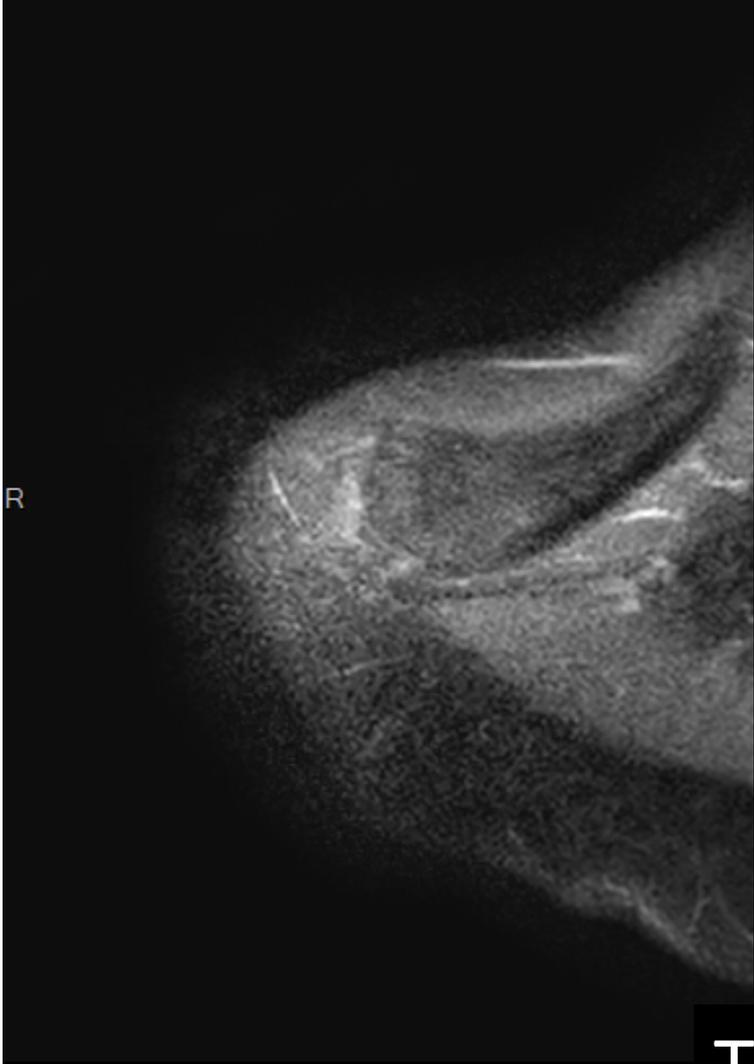

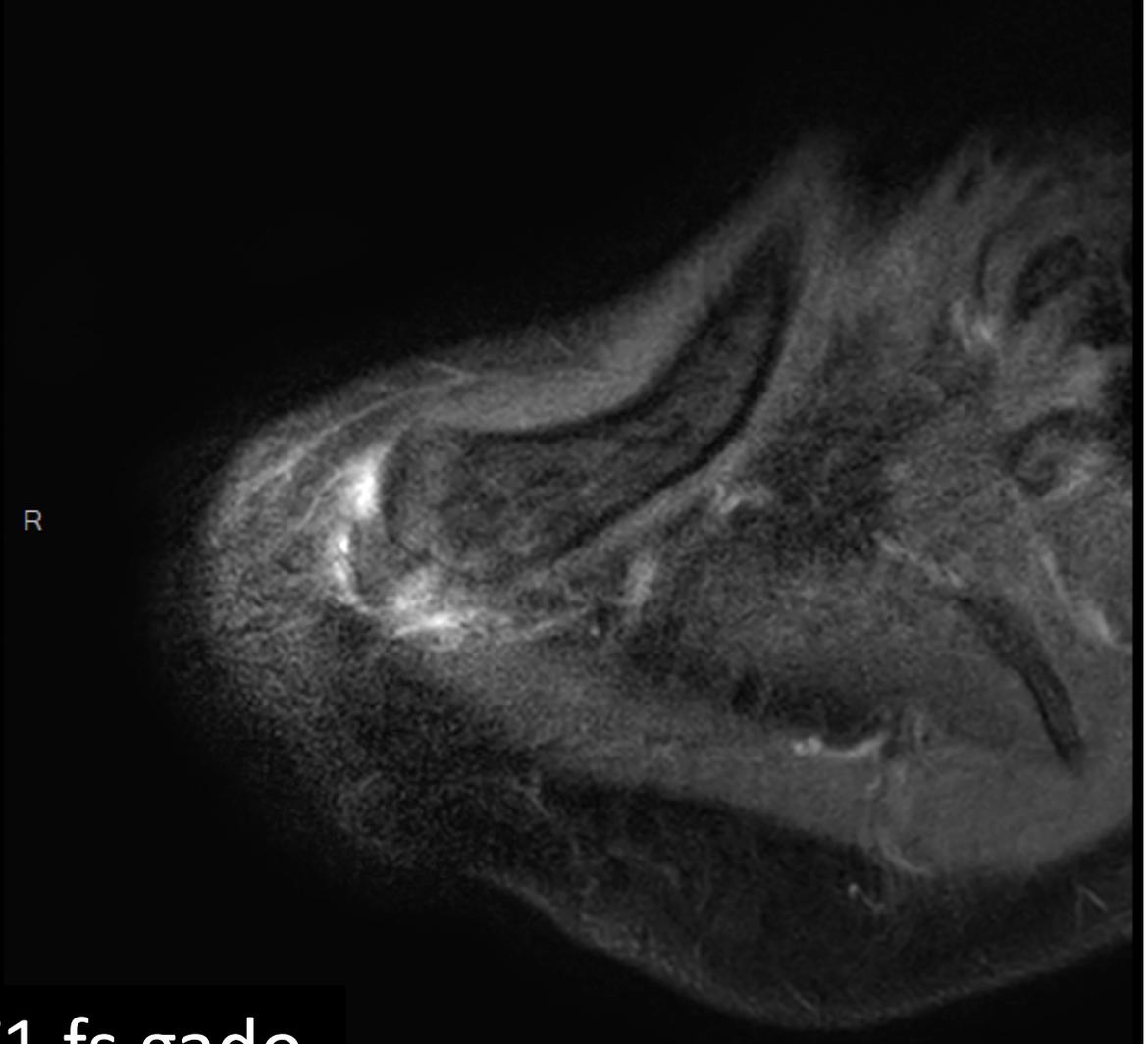

T1 fs gado



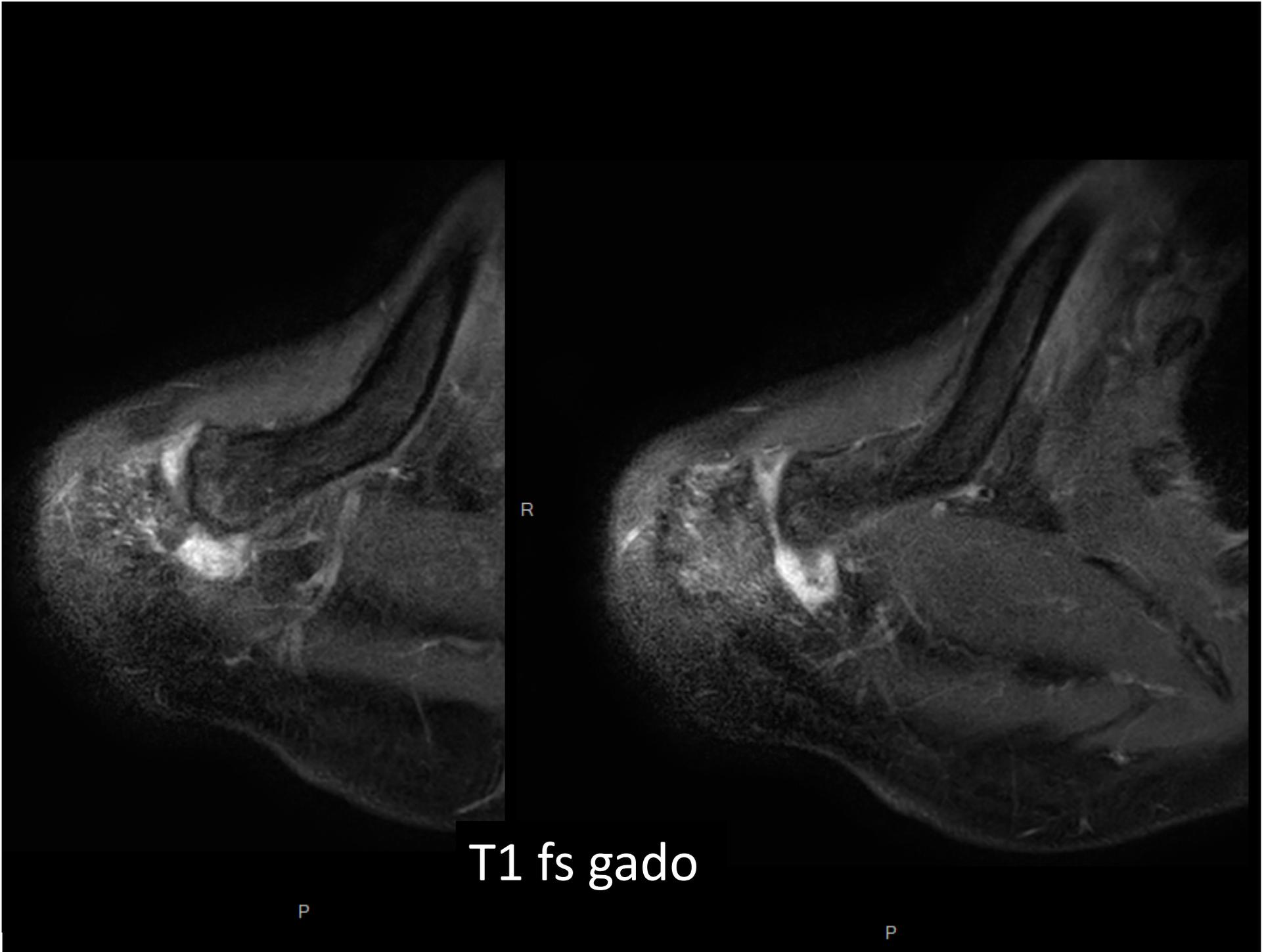

T1 fs gado



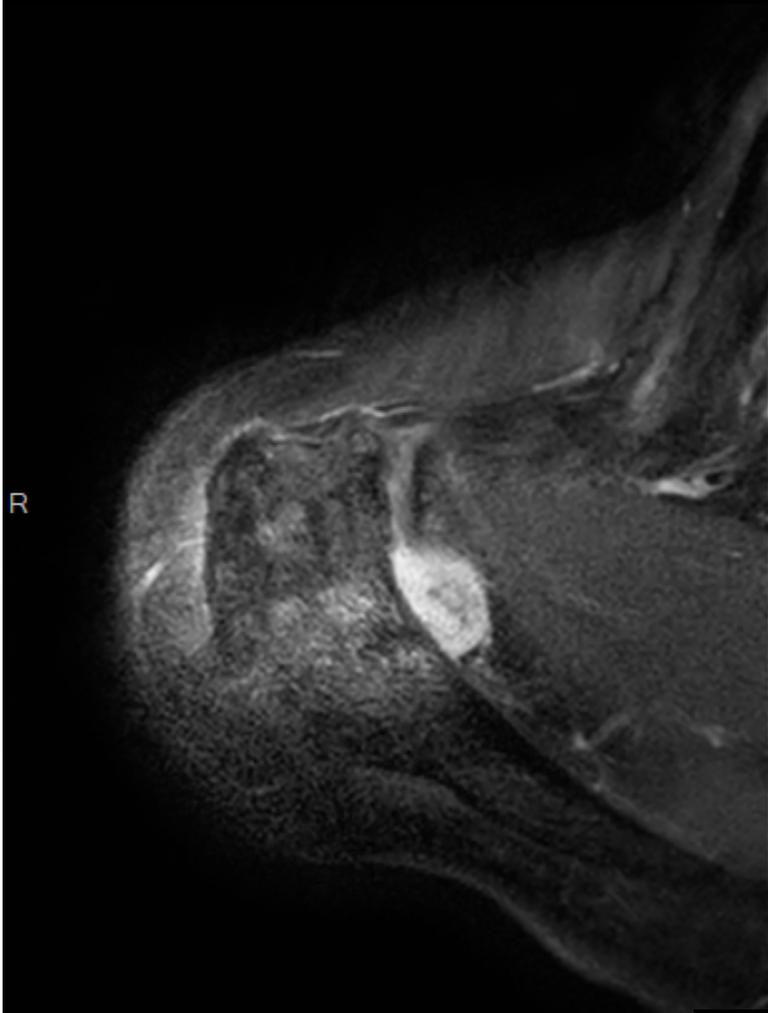

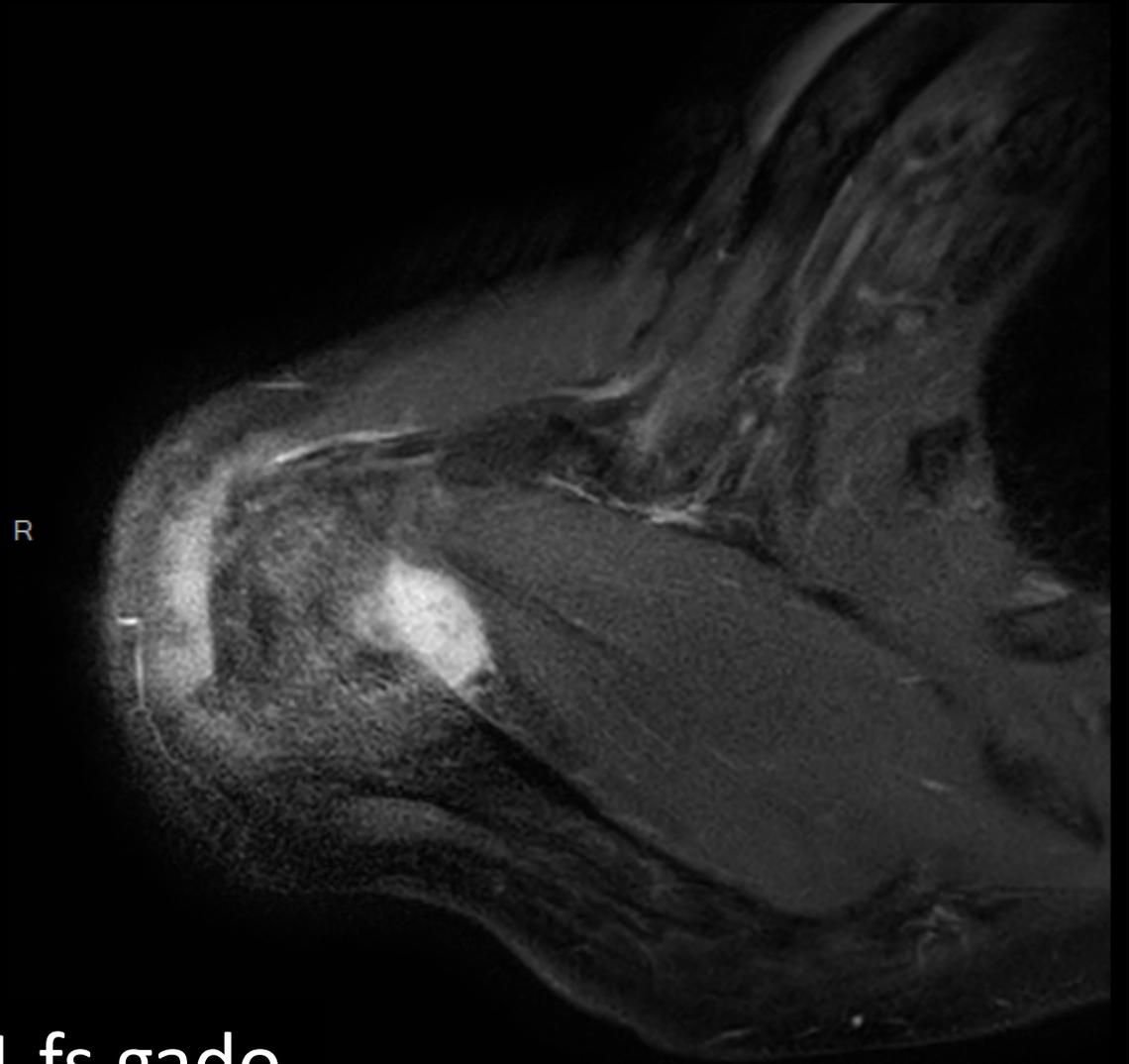

T1 fs gado



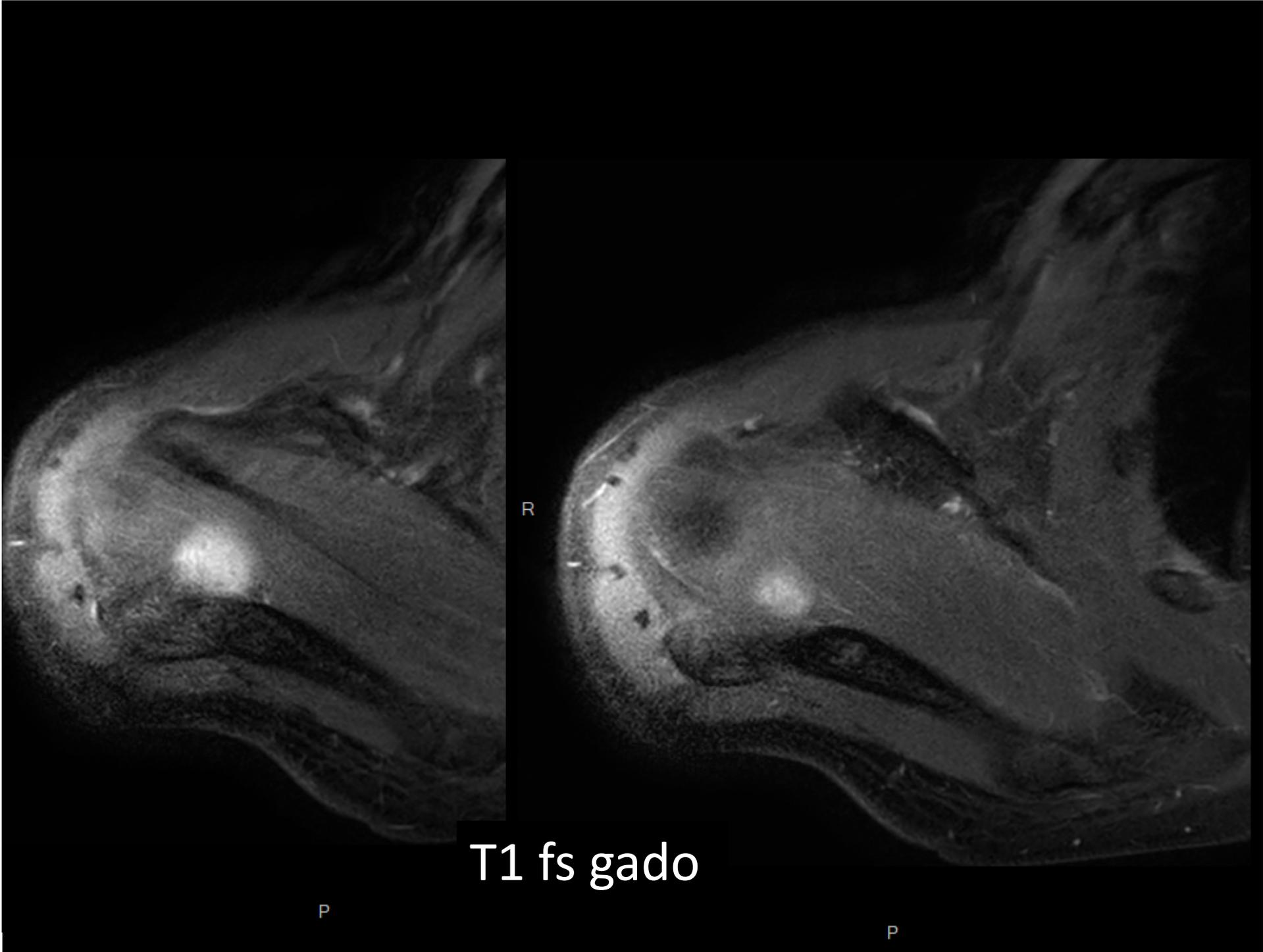

T1 fs gado

P

P



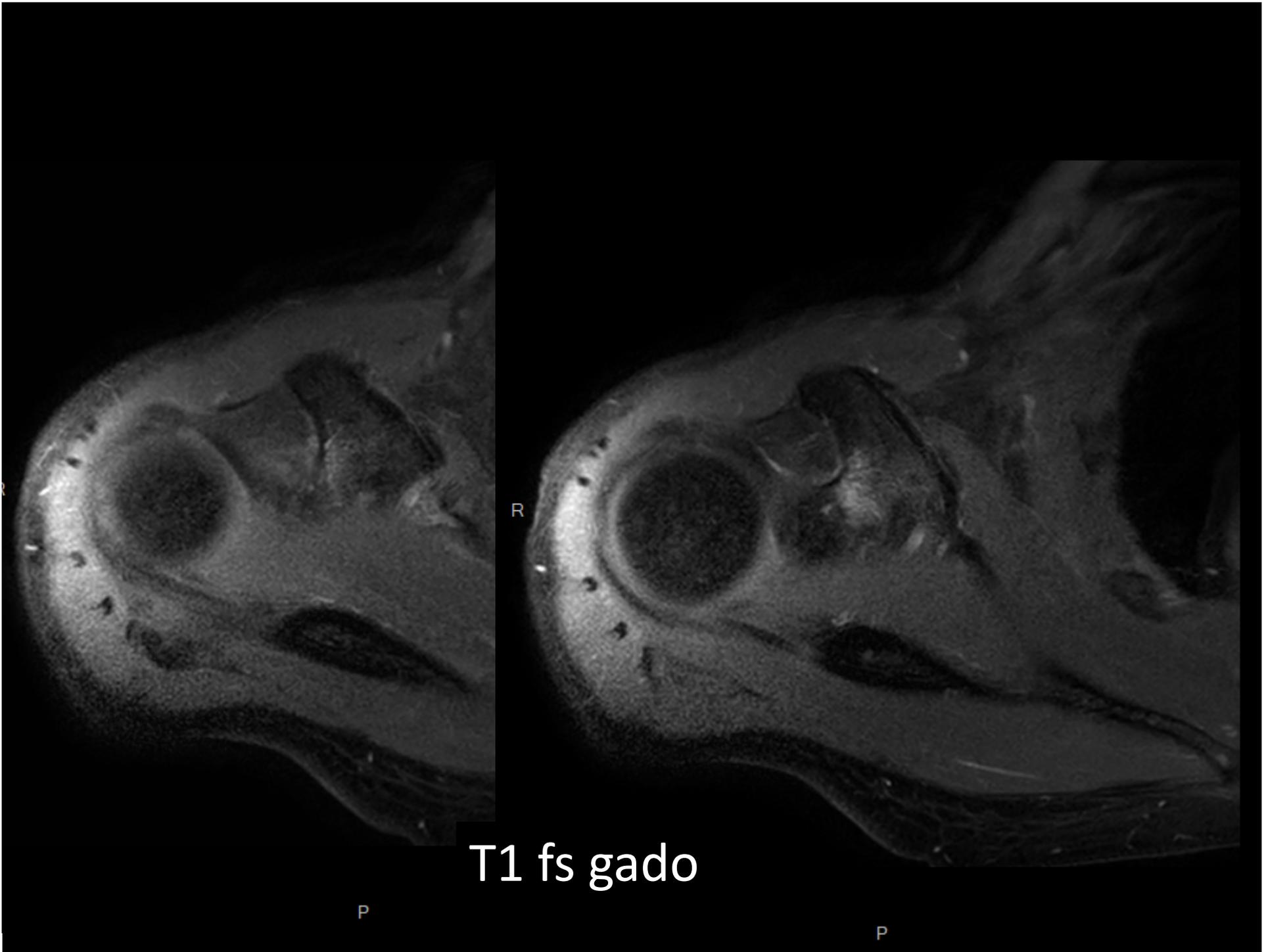

T1 fs gado



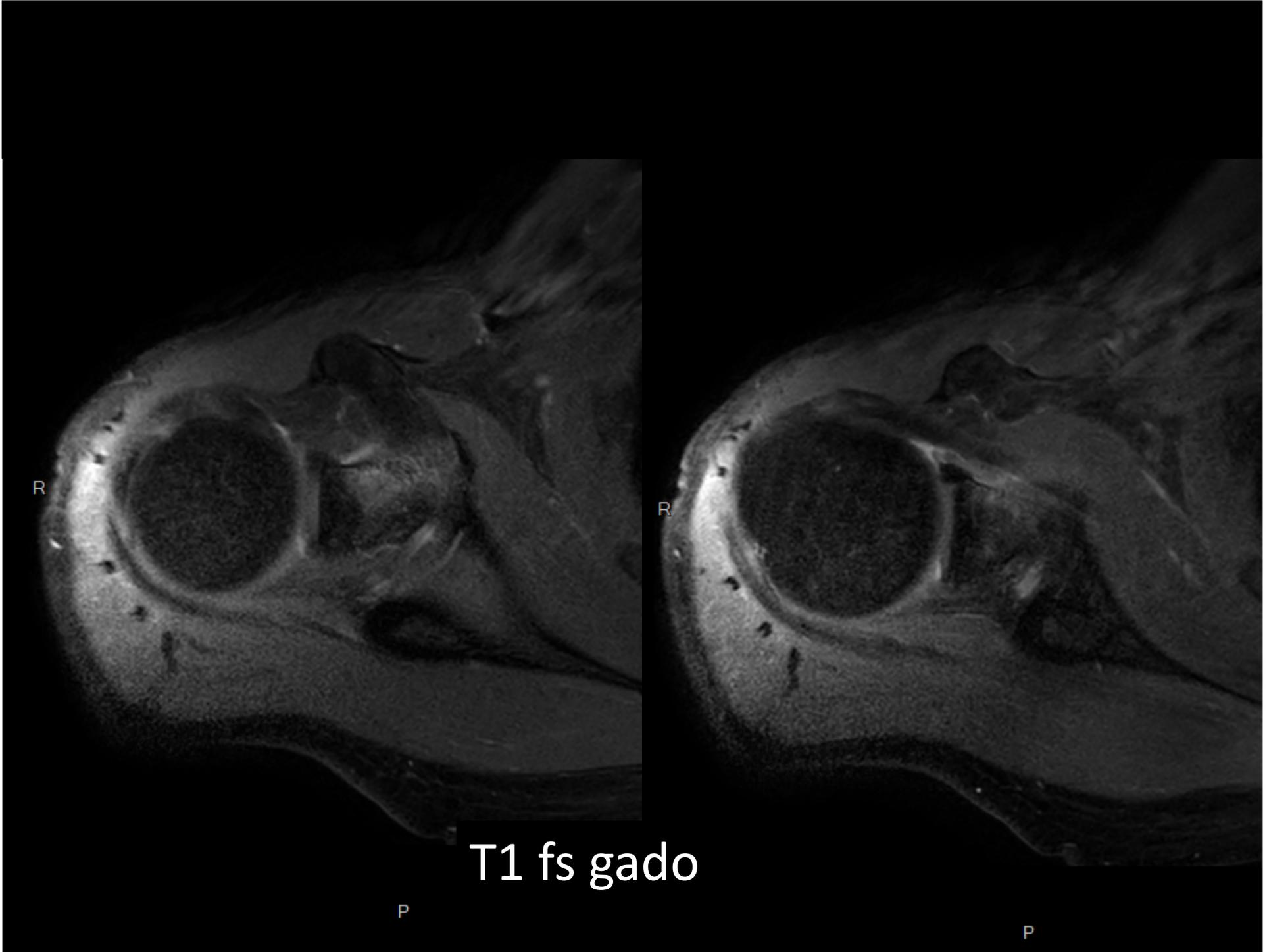

CAS 5

Votre diagnostic :

Une feuille google vous sera transmise ce vendredi 8 janvier afin d'exprimer votre proposition diagnostique.

Les dossiers seront discutés lors du congrès.

Merci pour votre participation.